

علائم پوستی بیماریهای روماتیسمی

Heliotrope







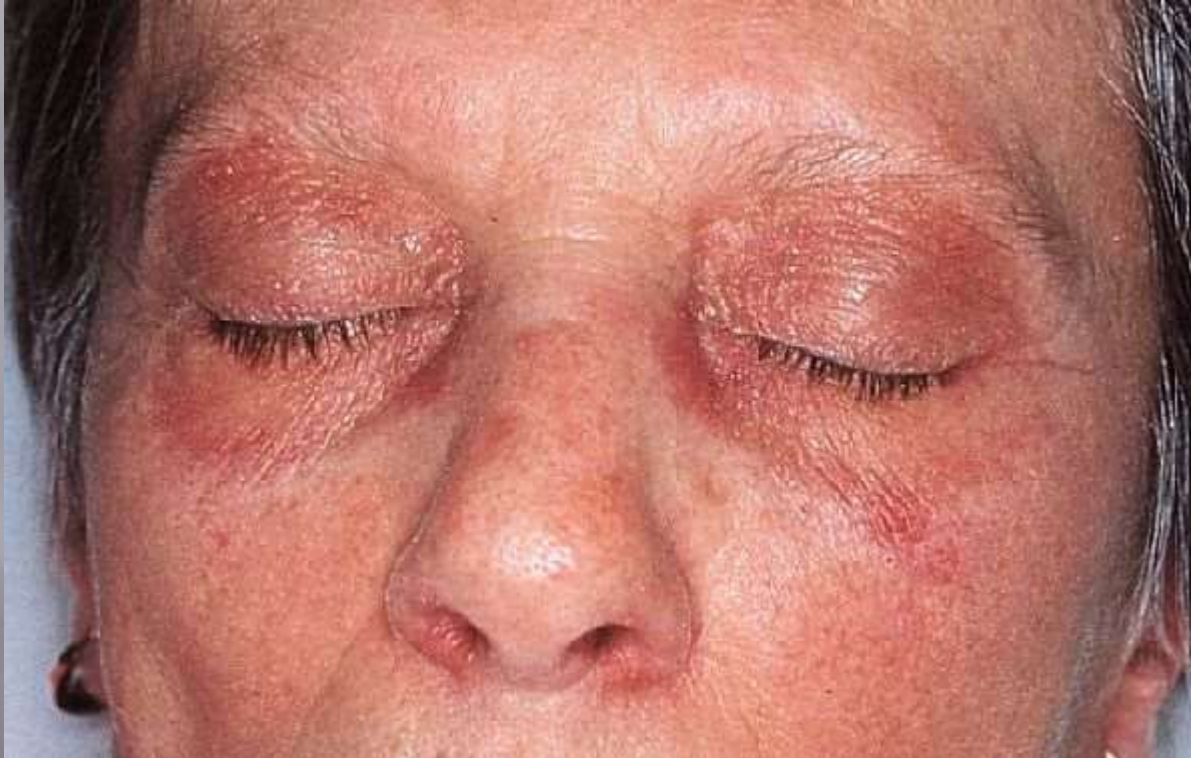

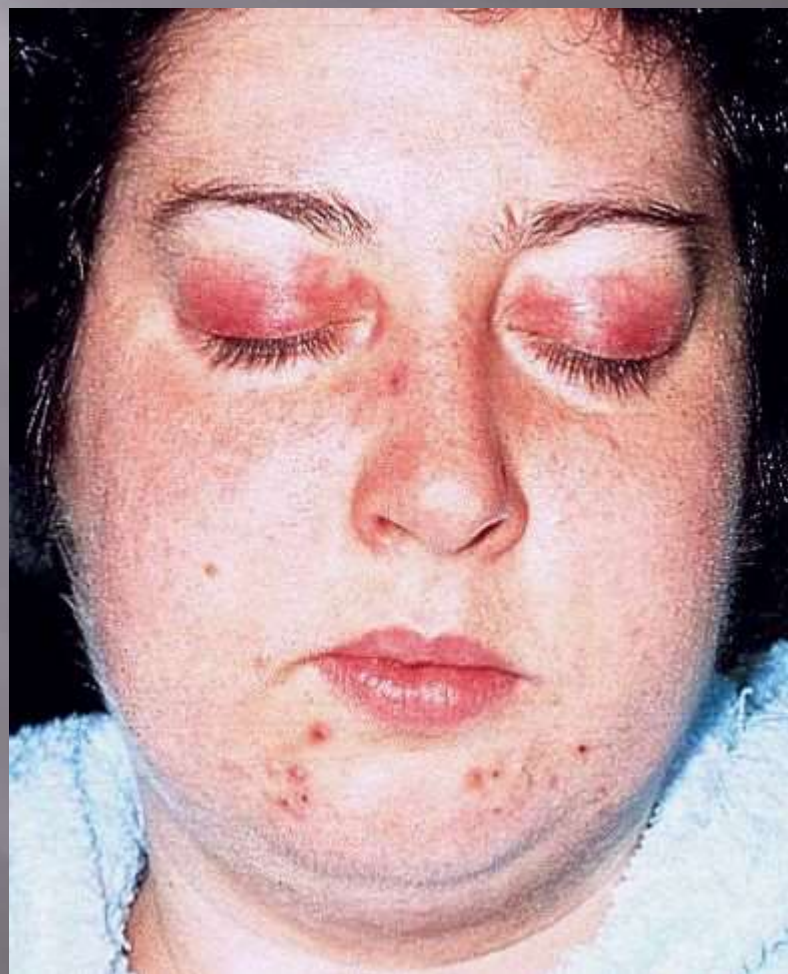

Gotttron papules







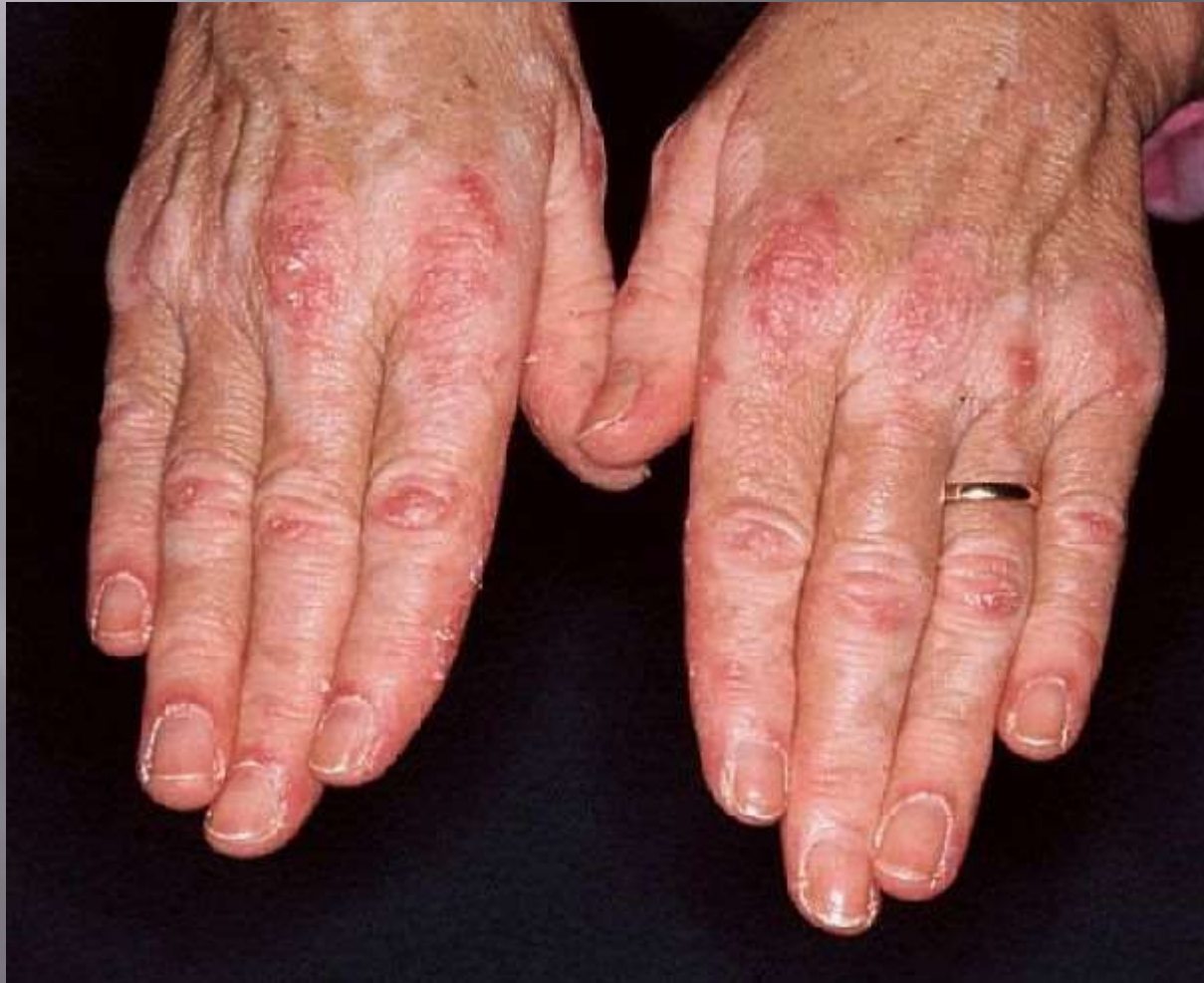

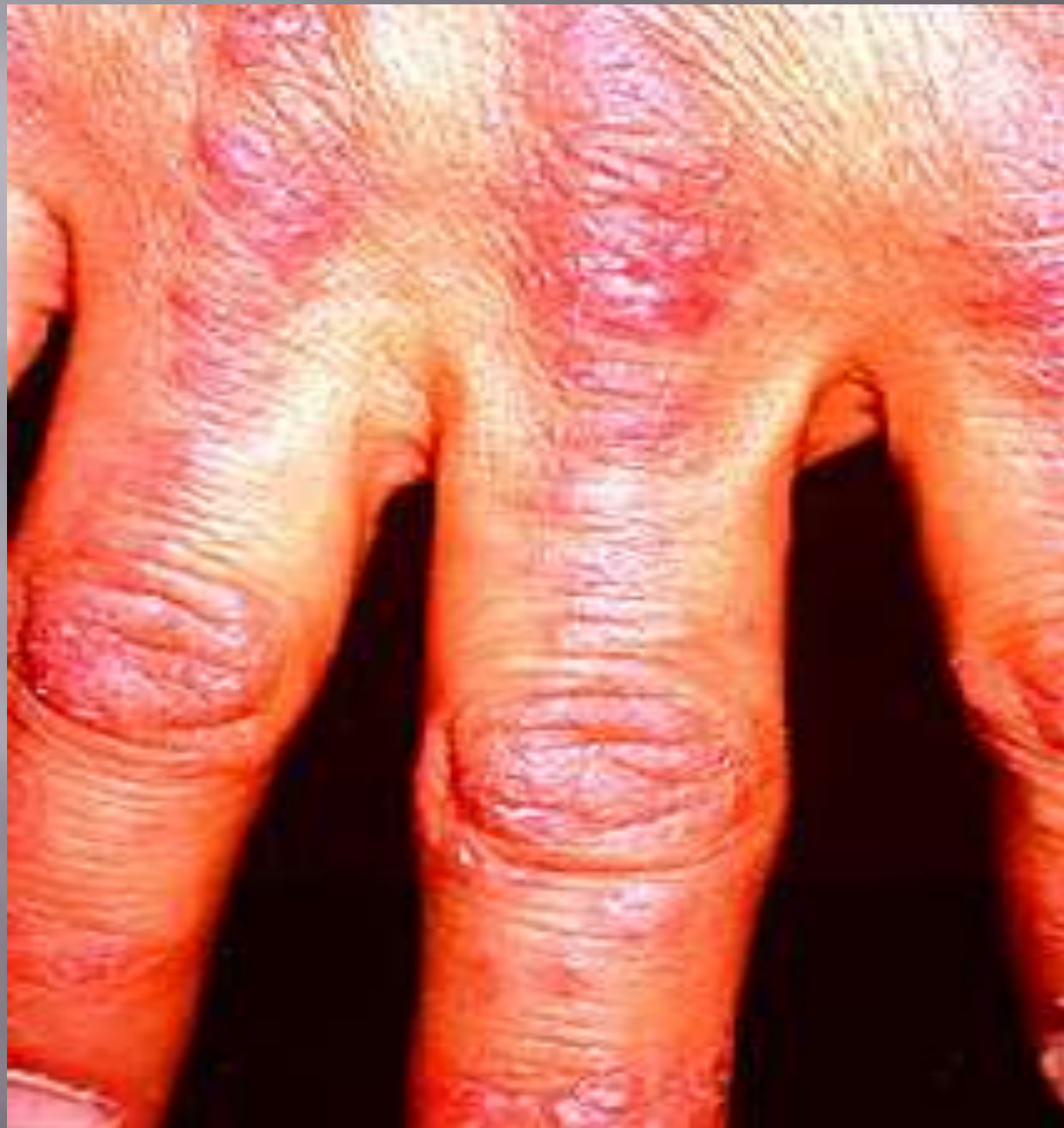

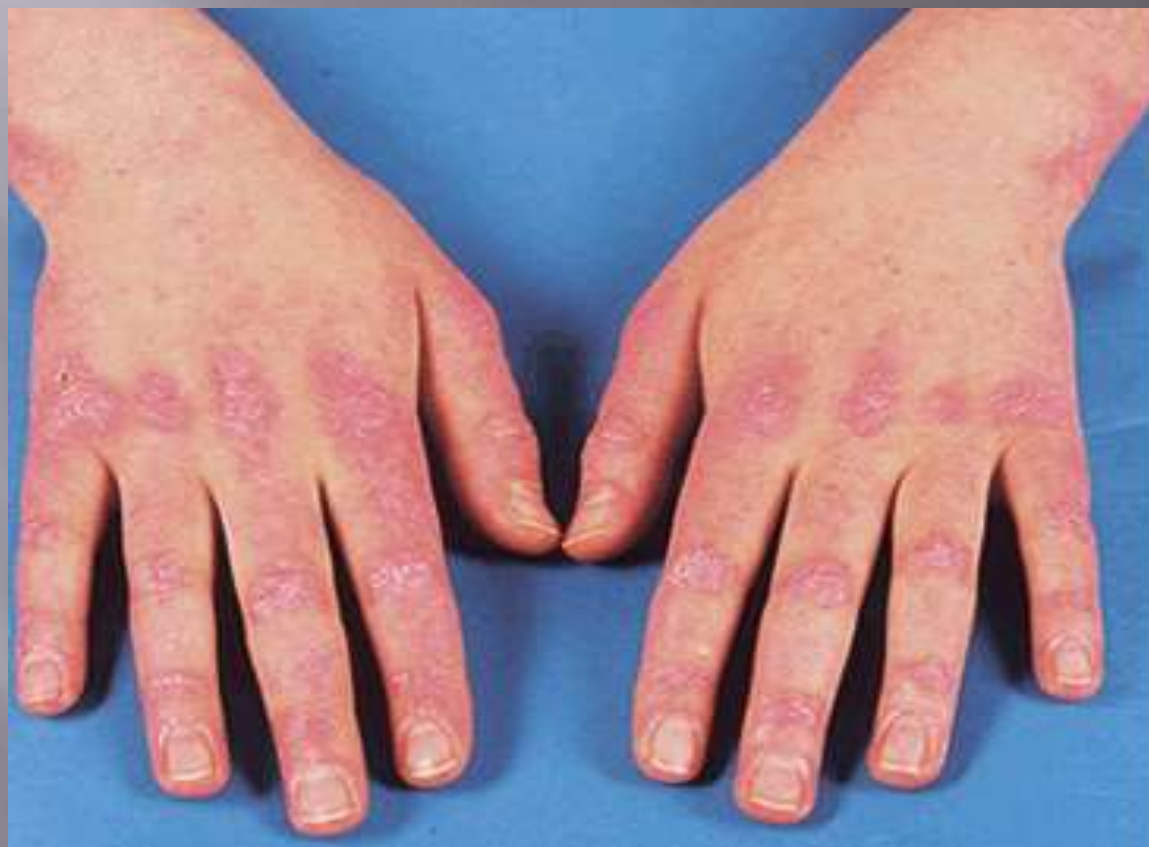

Gotttron papules





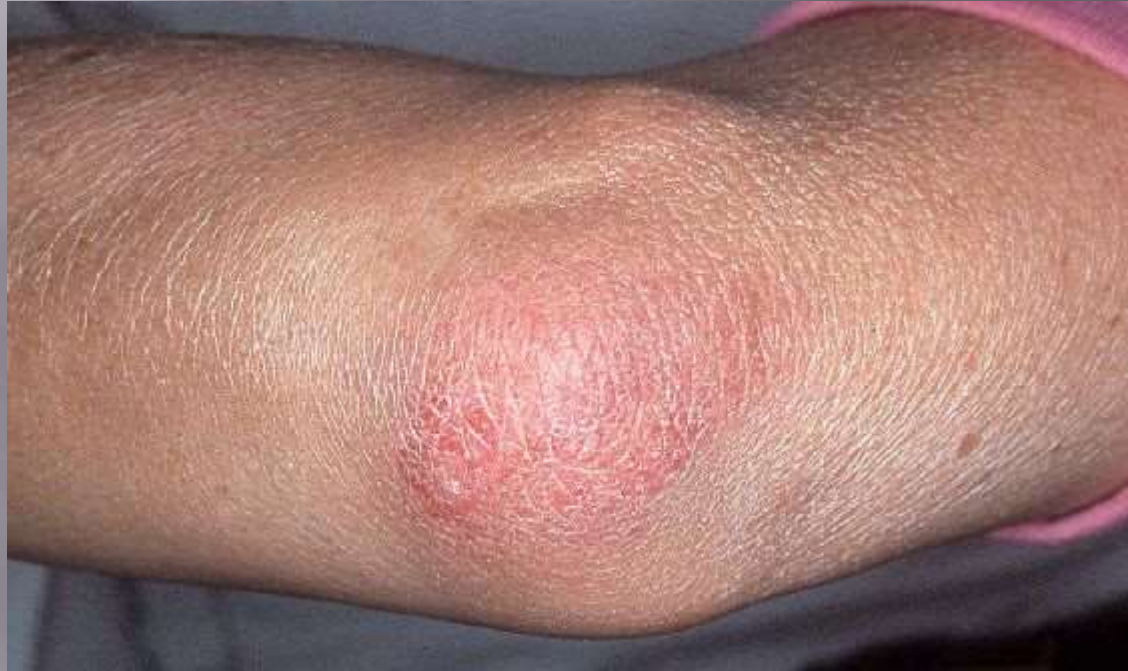

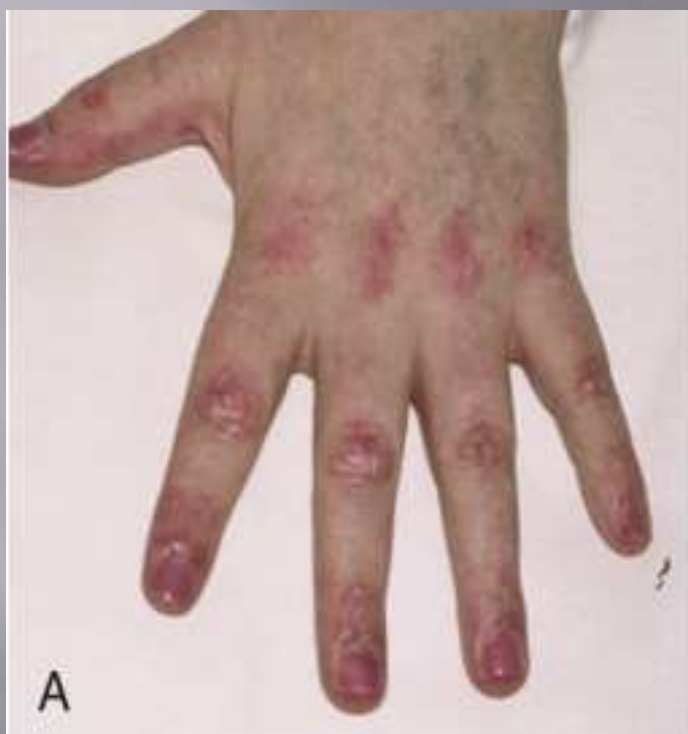

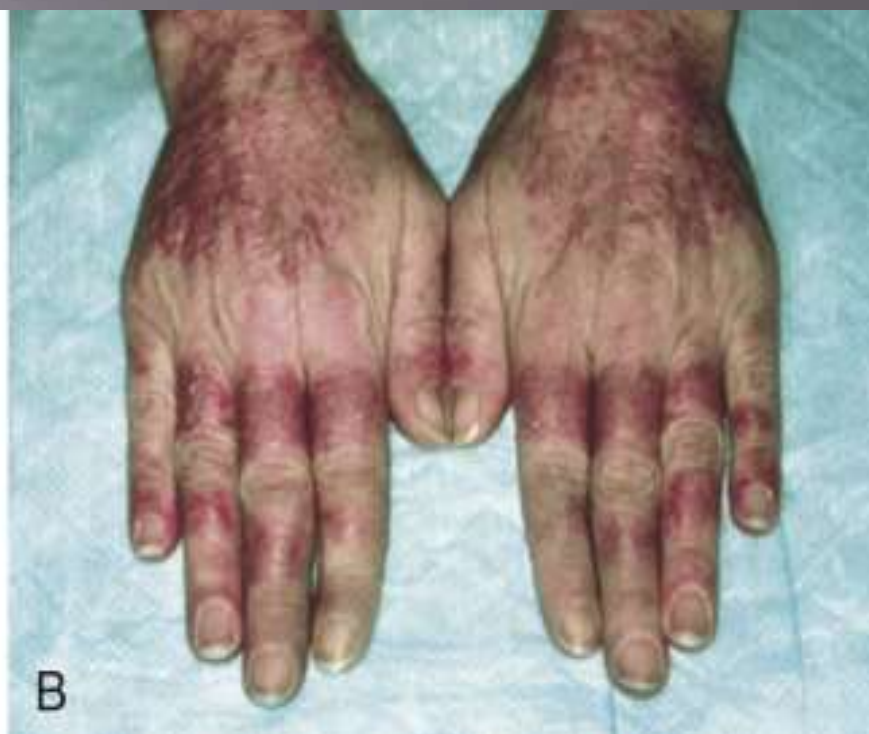

V sign



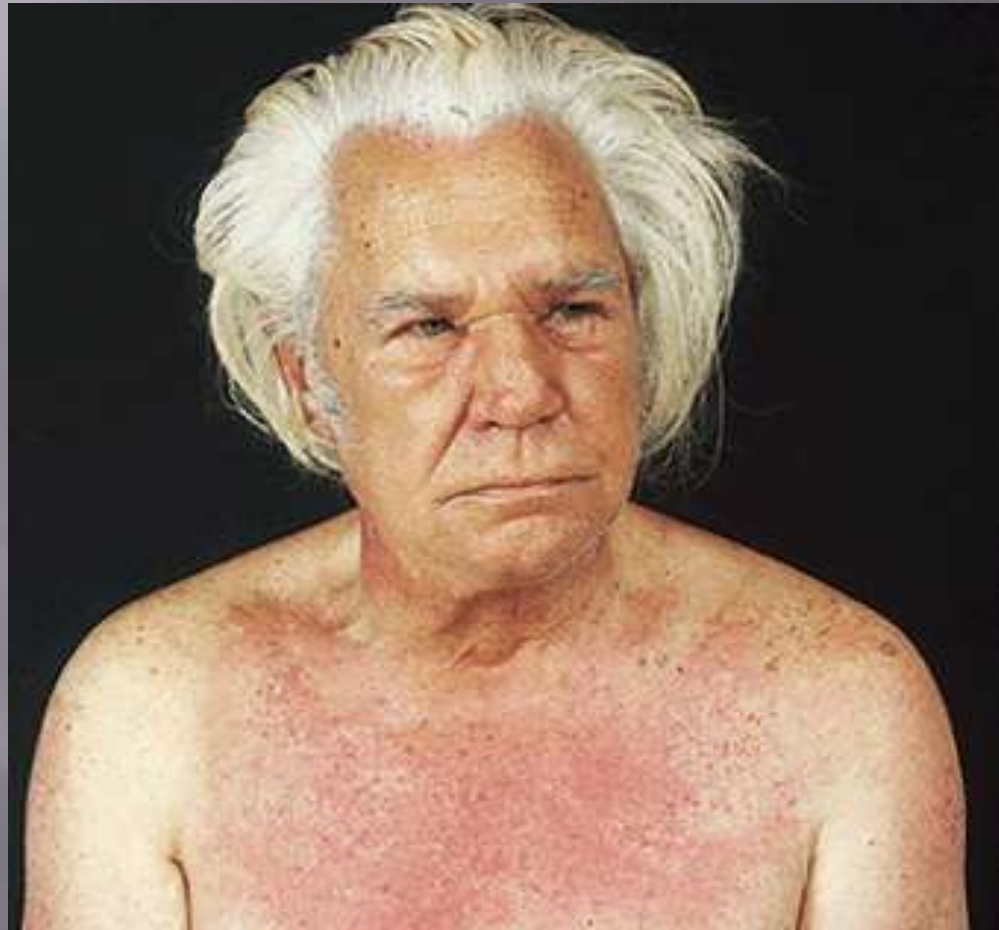

Shawl sign



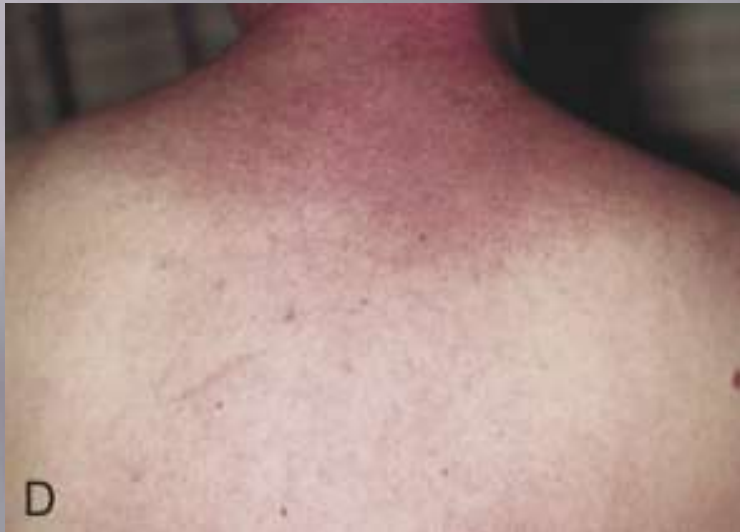

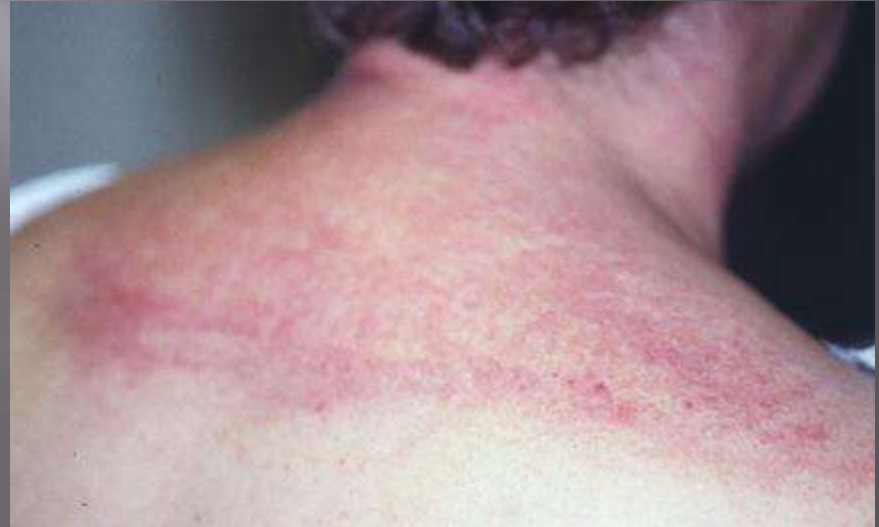

Mechanic's hand





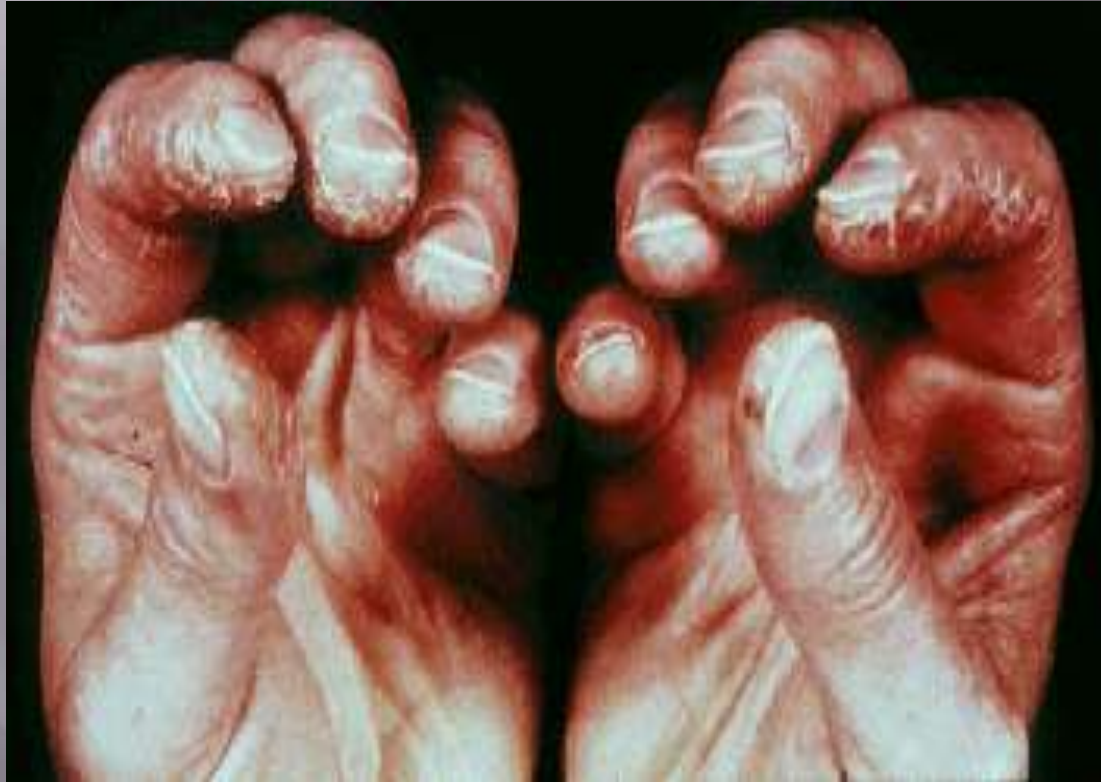

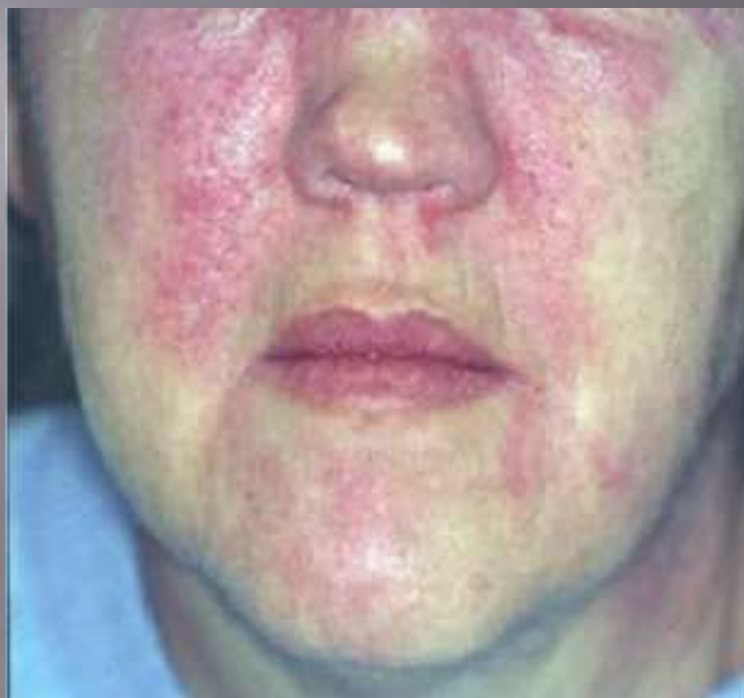

Periungual changes



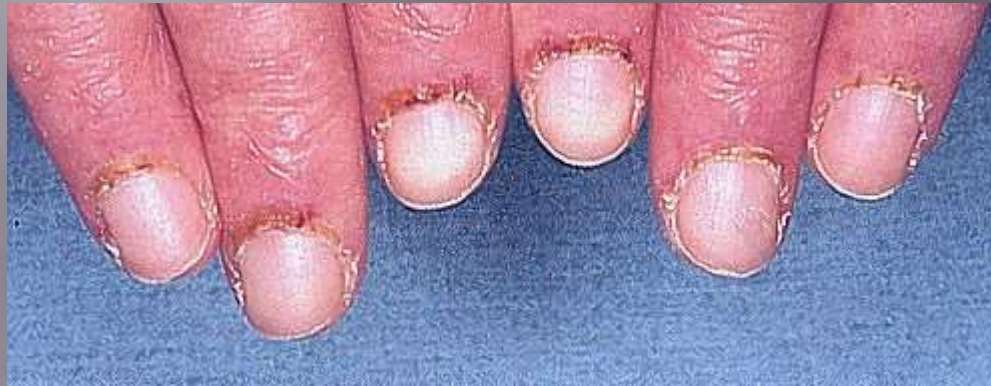

Periungual erythema



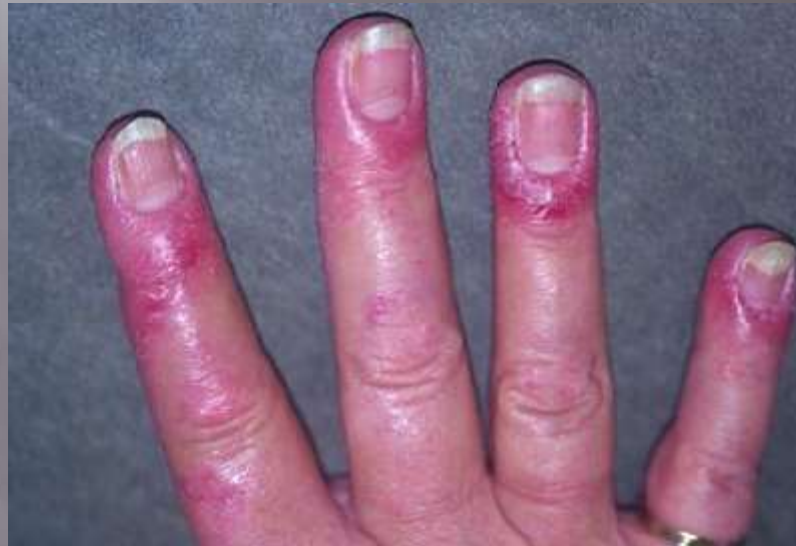

Calcinosis



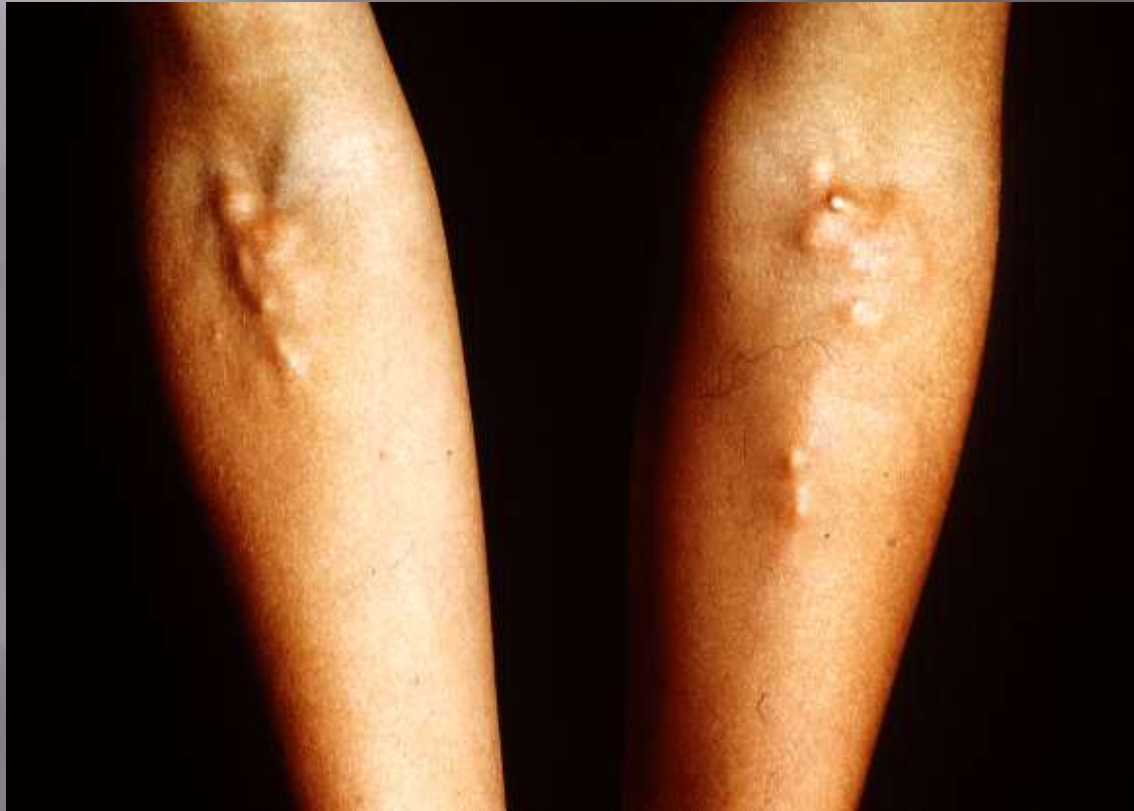

Butterfly malar rash



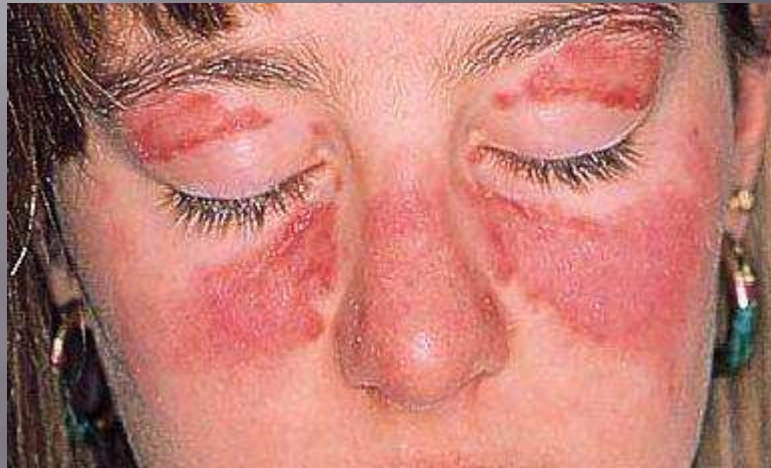

Acute seborrheic dermatitis



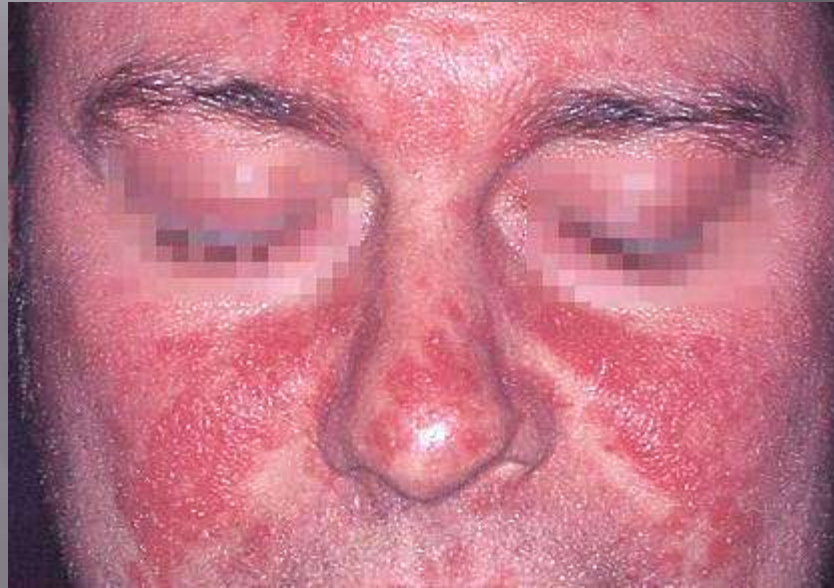

Vasculitic lesions



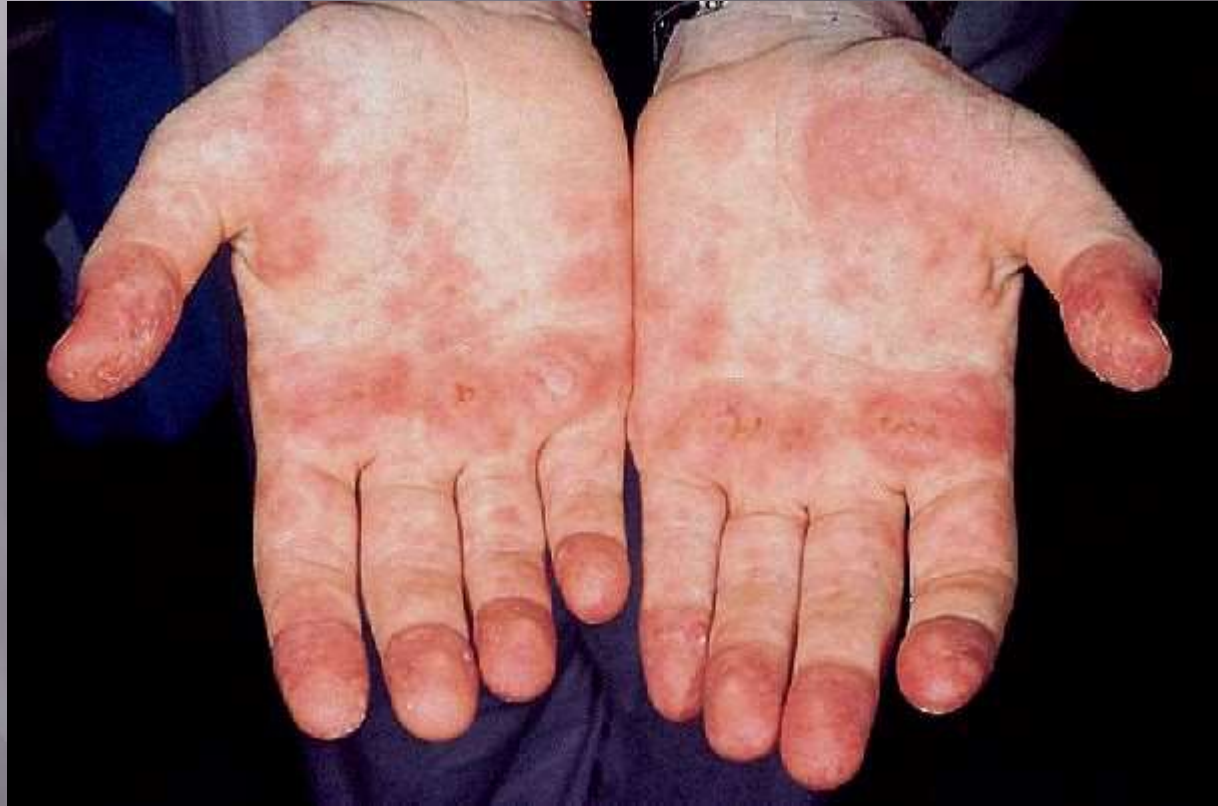

Vasculitic lesions



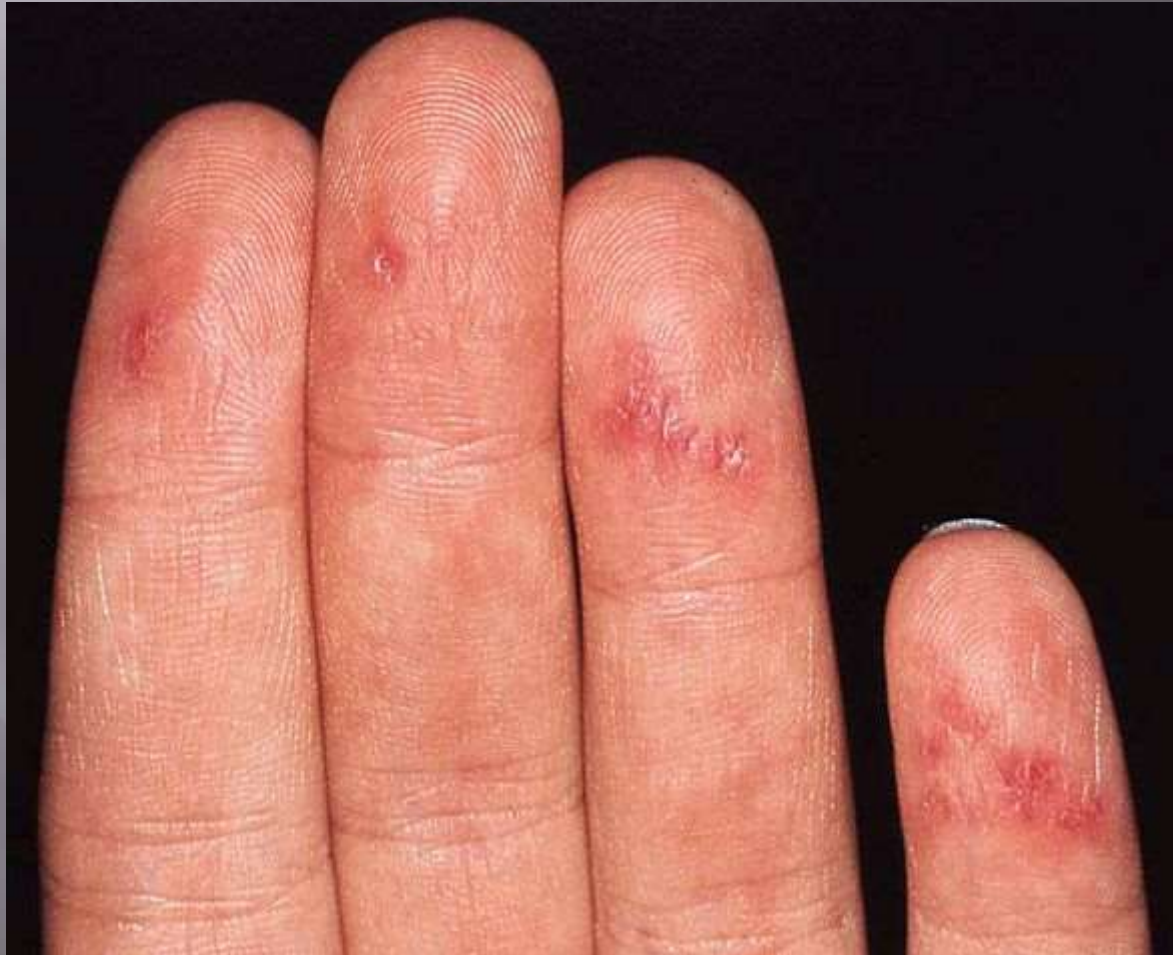

Mucosal ulcerations



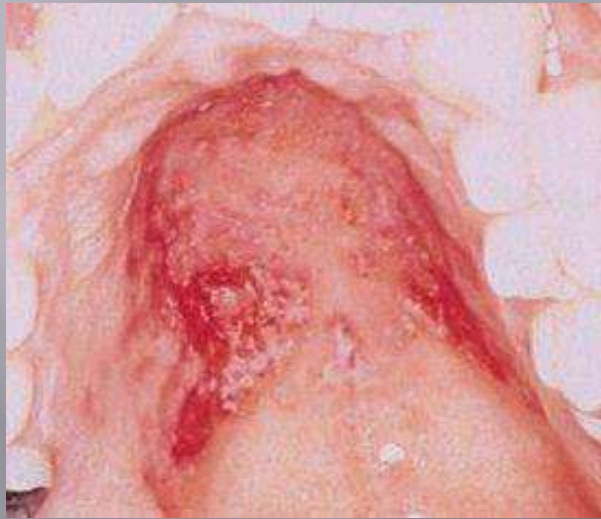

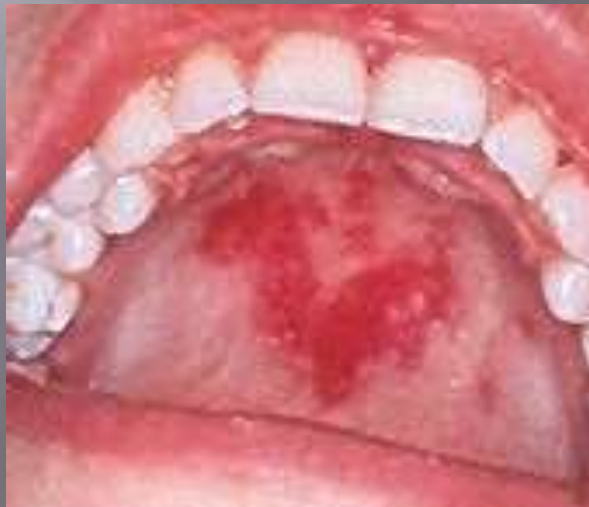

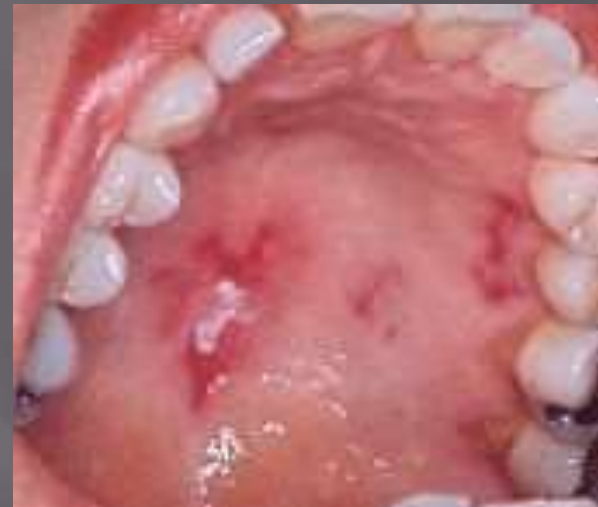

Subacute Cutaneous Lupus Erythematosus





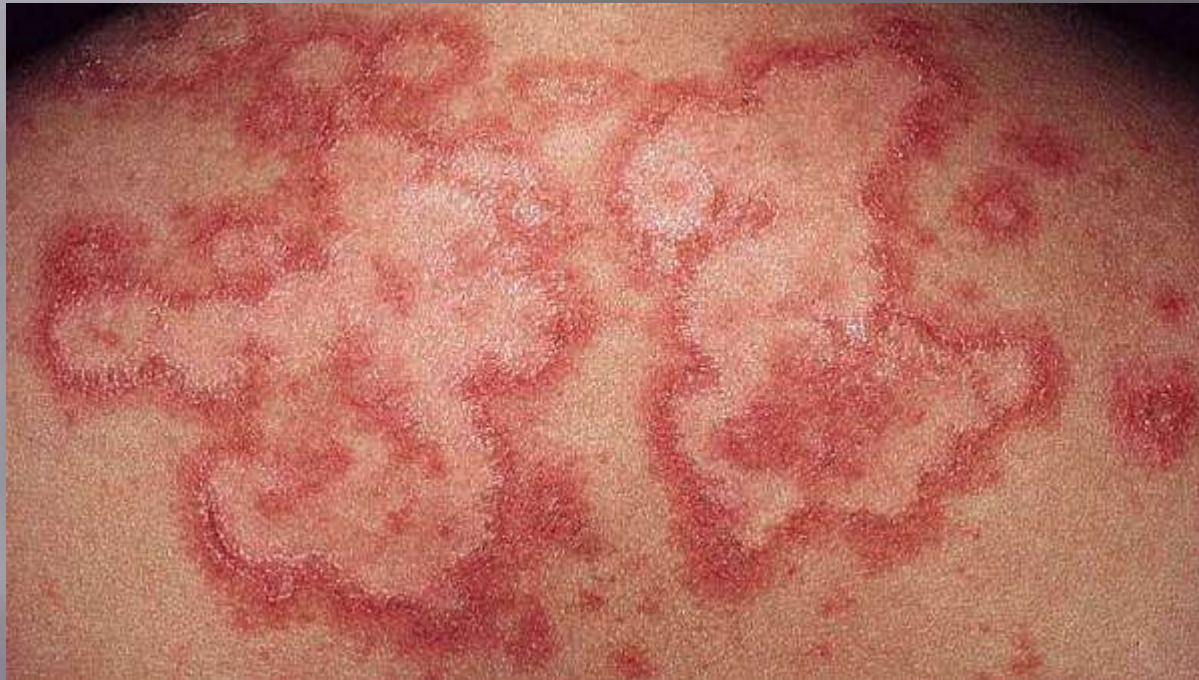

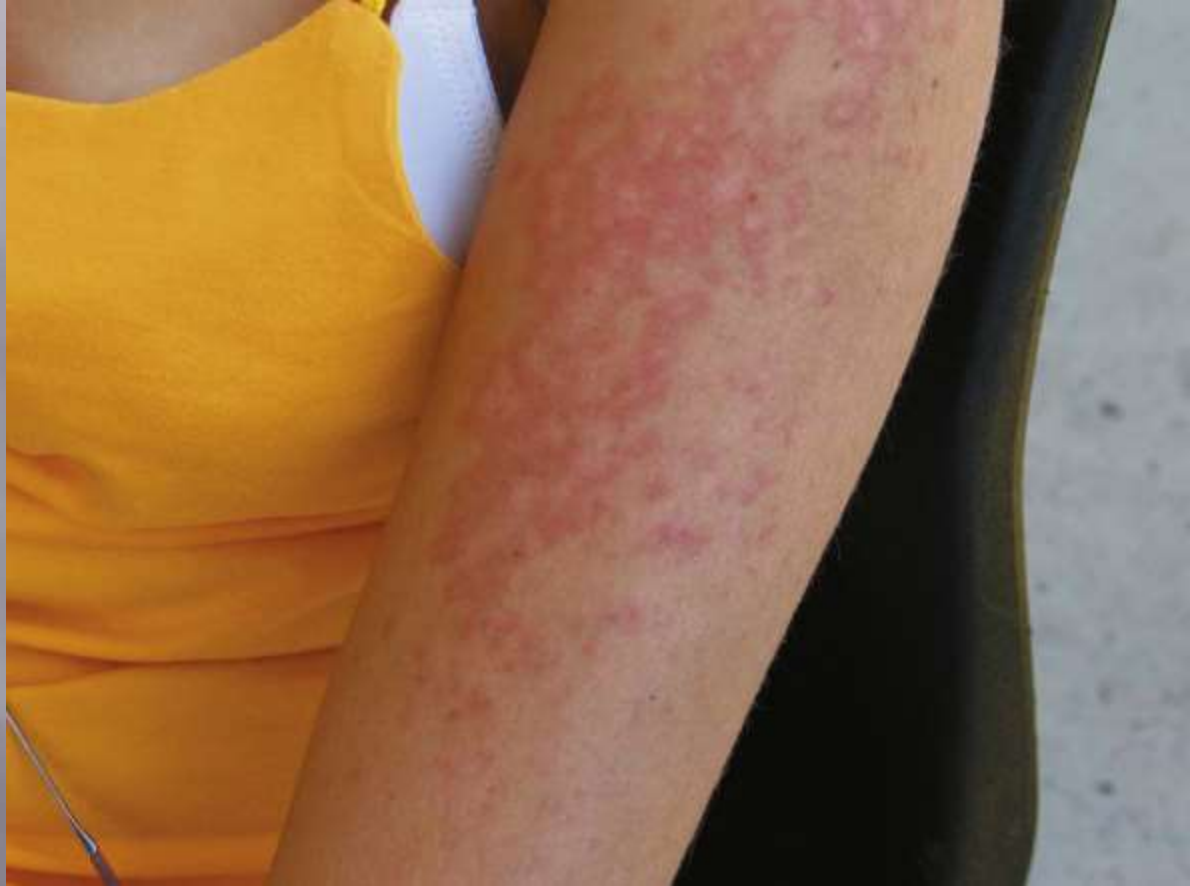

DLE



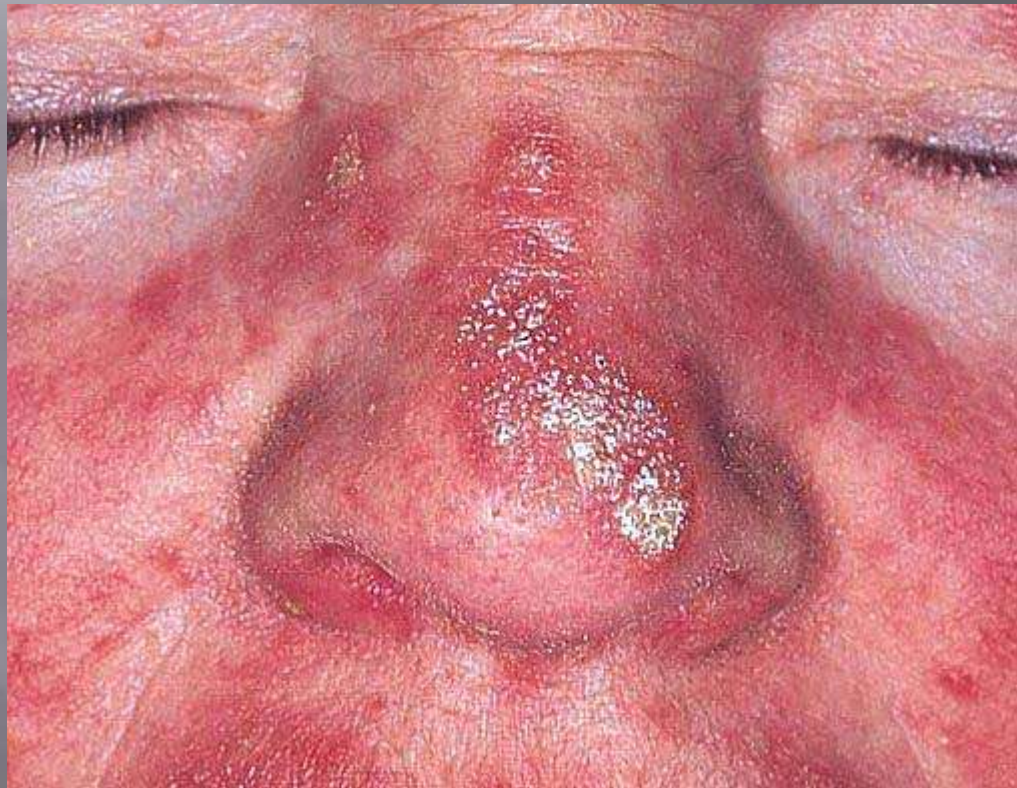

DLE





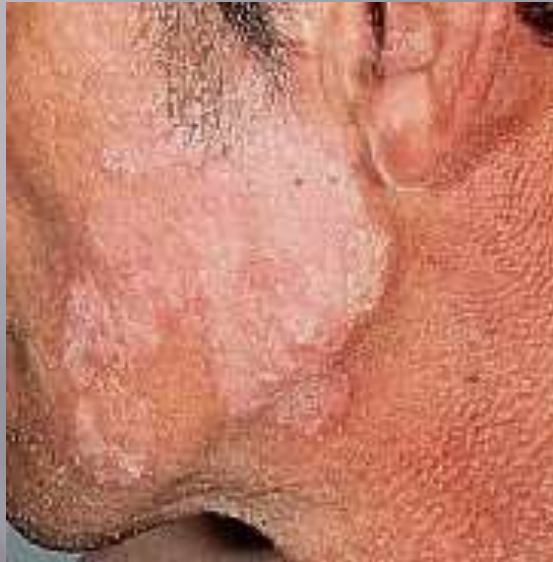

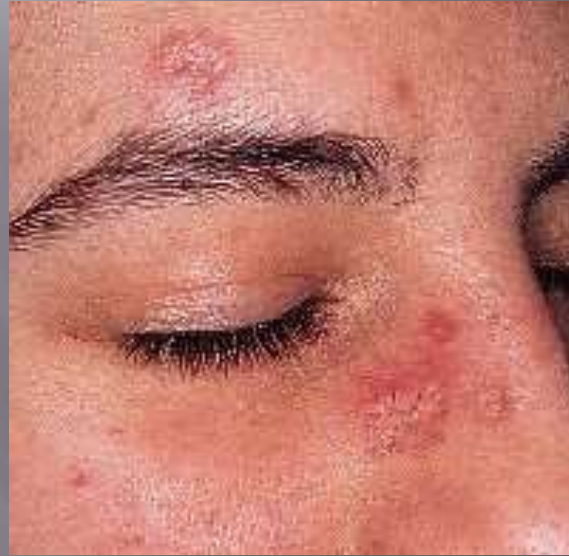

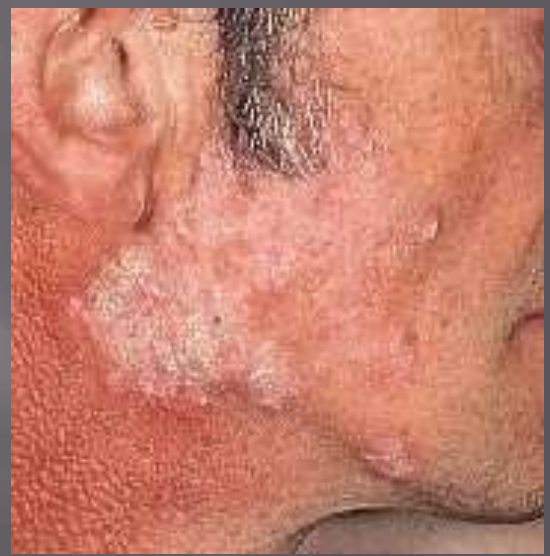

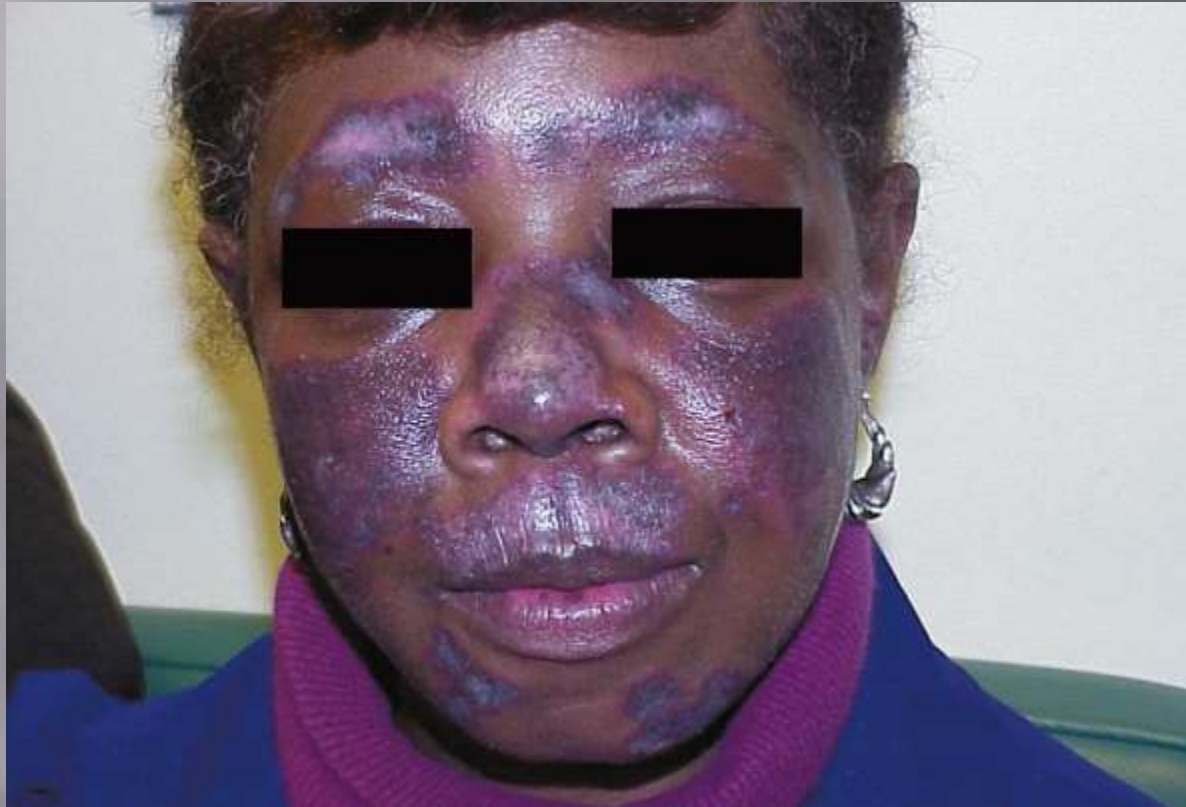

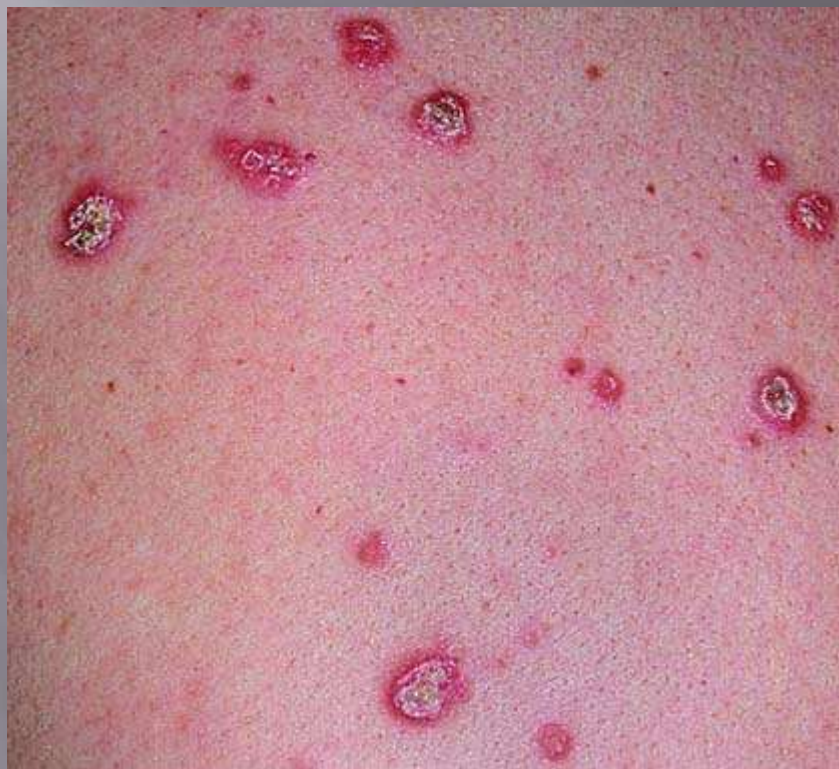

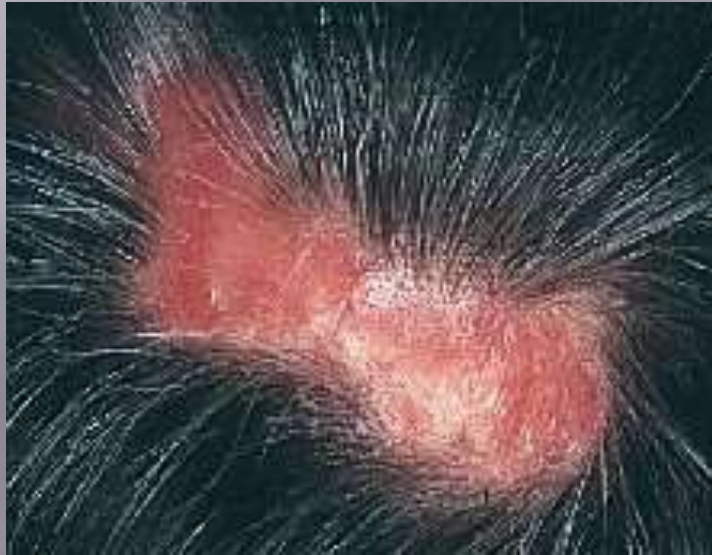

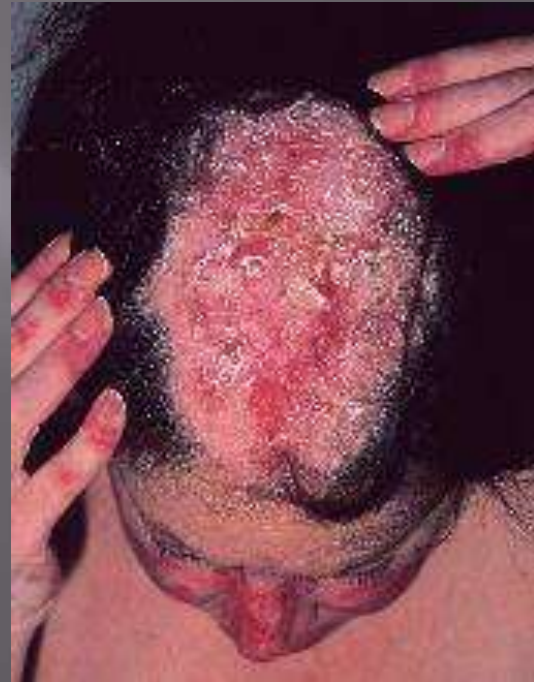

Neonatal lupus



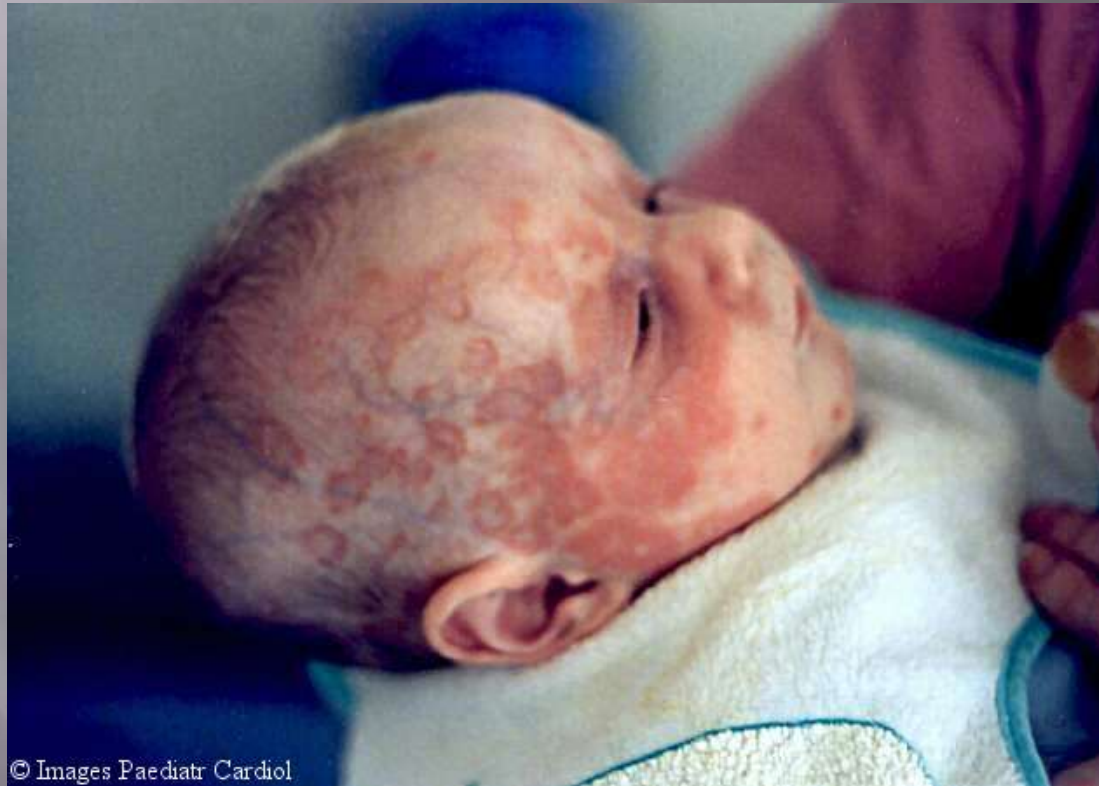

Lupus Band Test







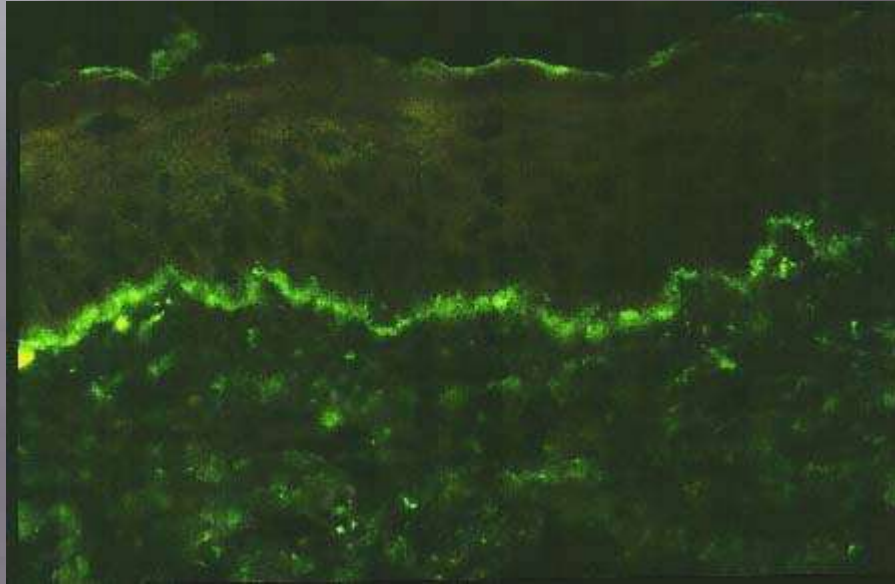

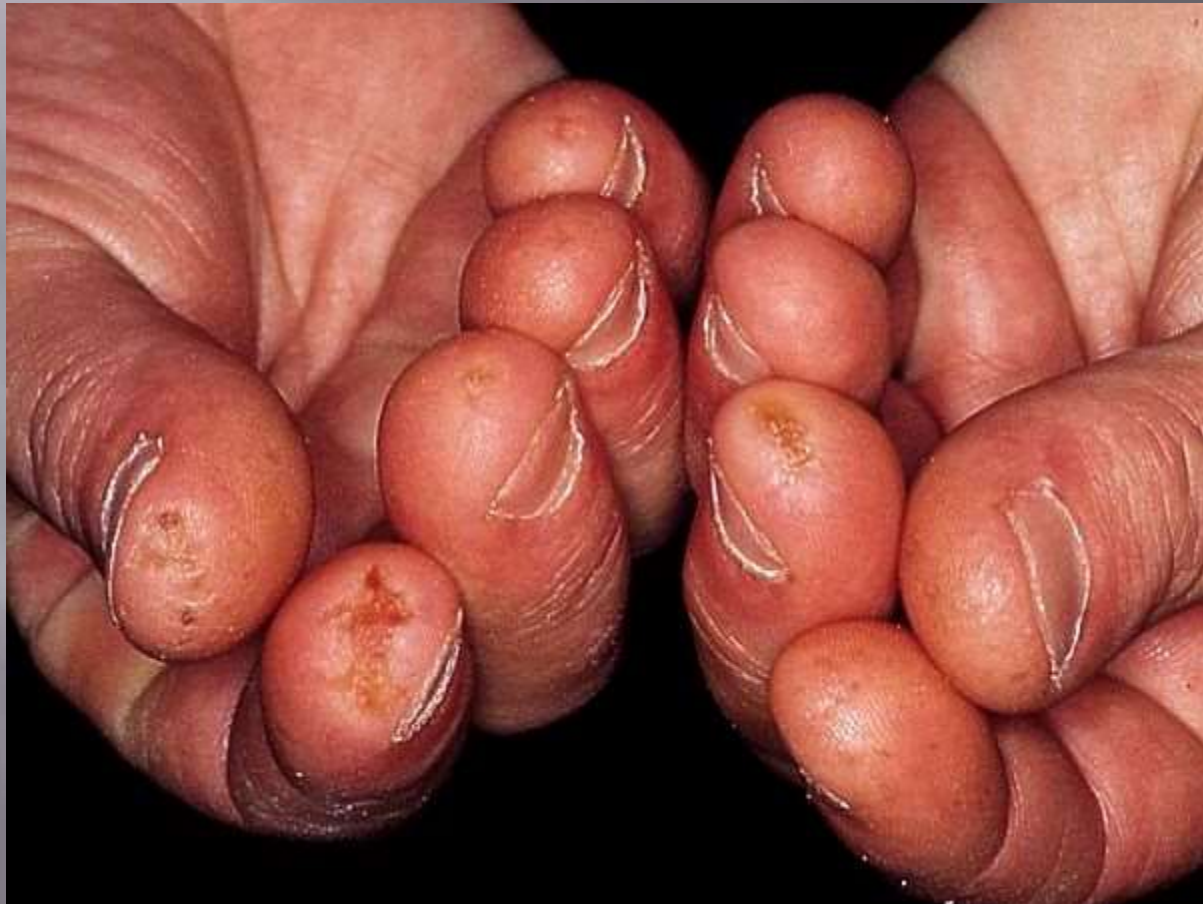

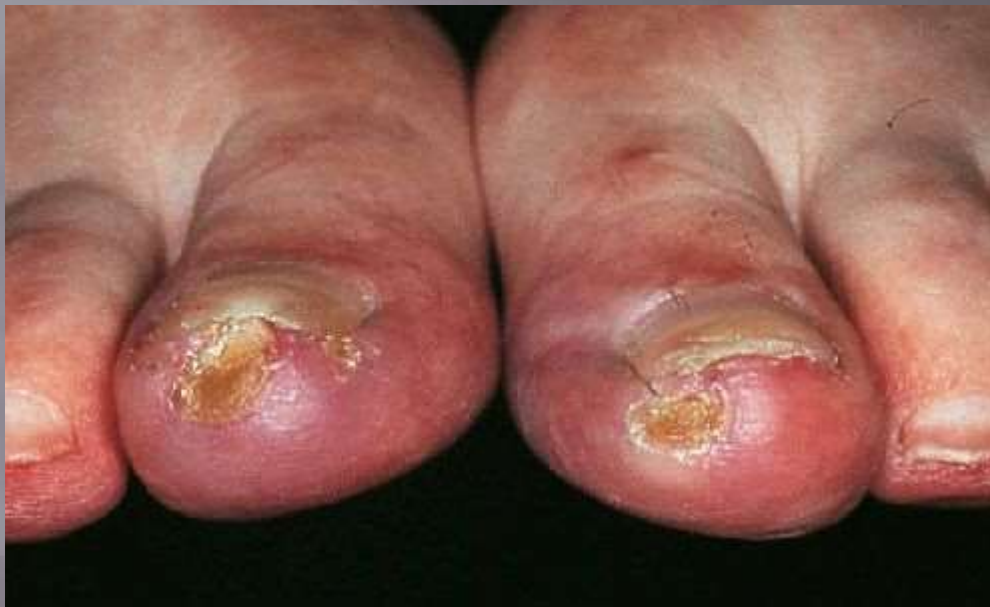

Calcinosis



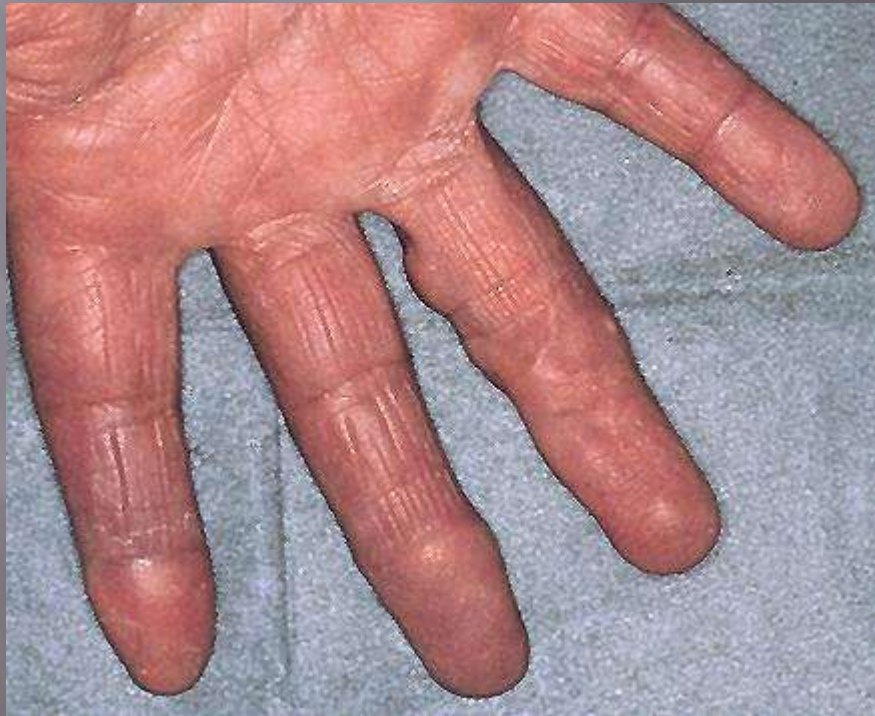

Morphea





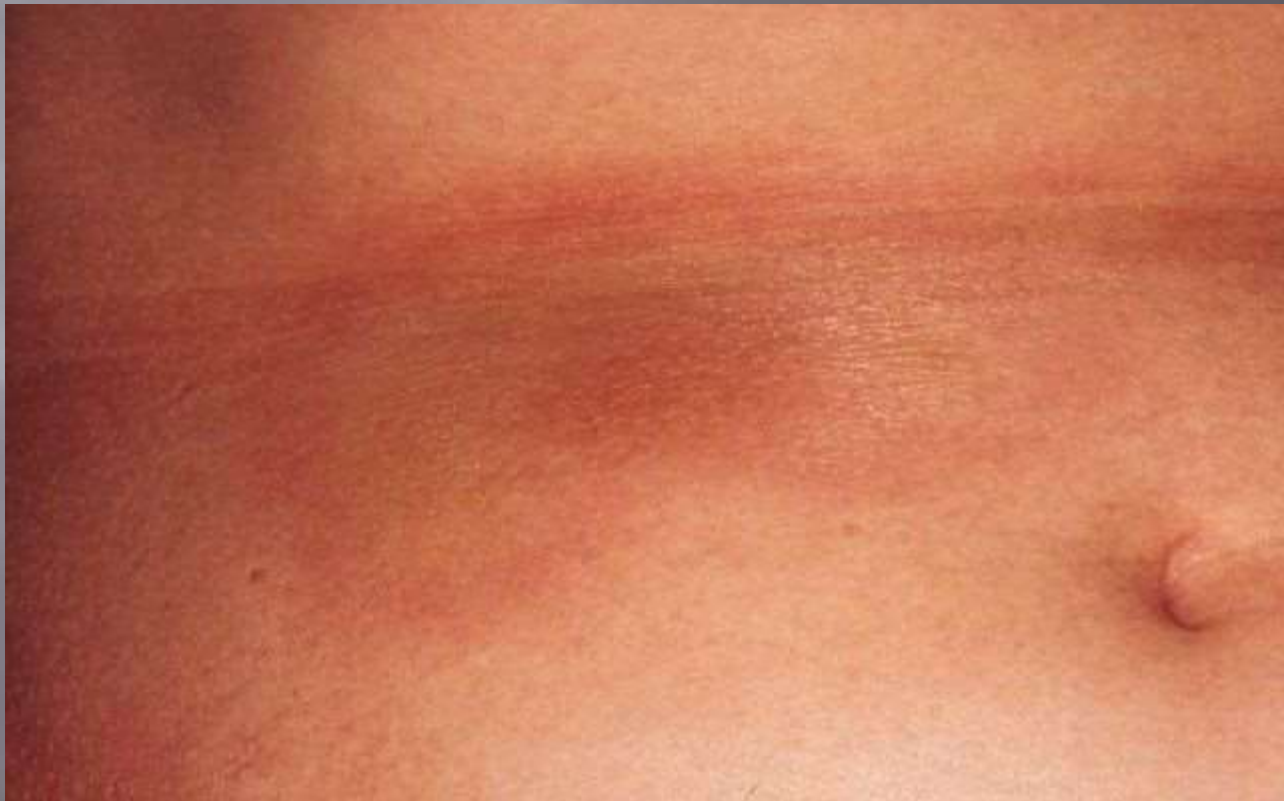

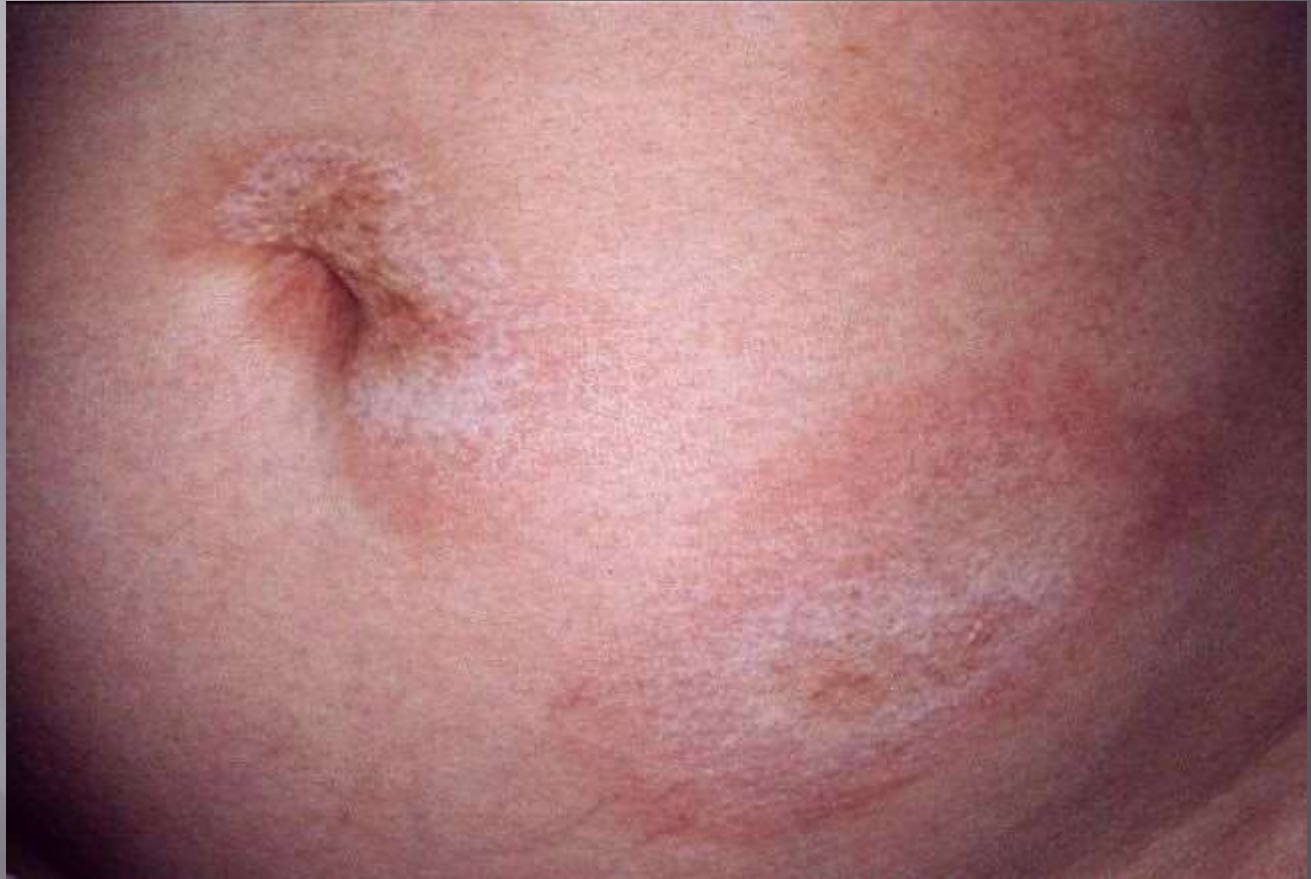

Linear scleroderma Coup de sabre





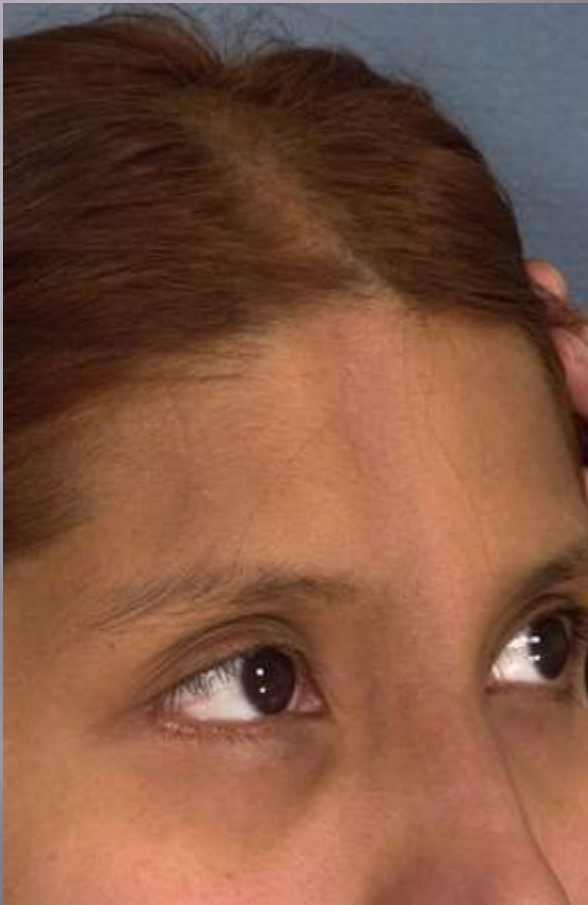

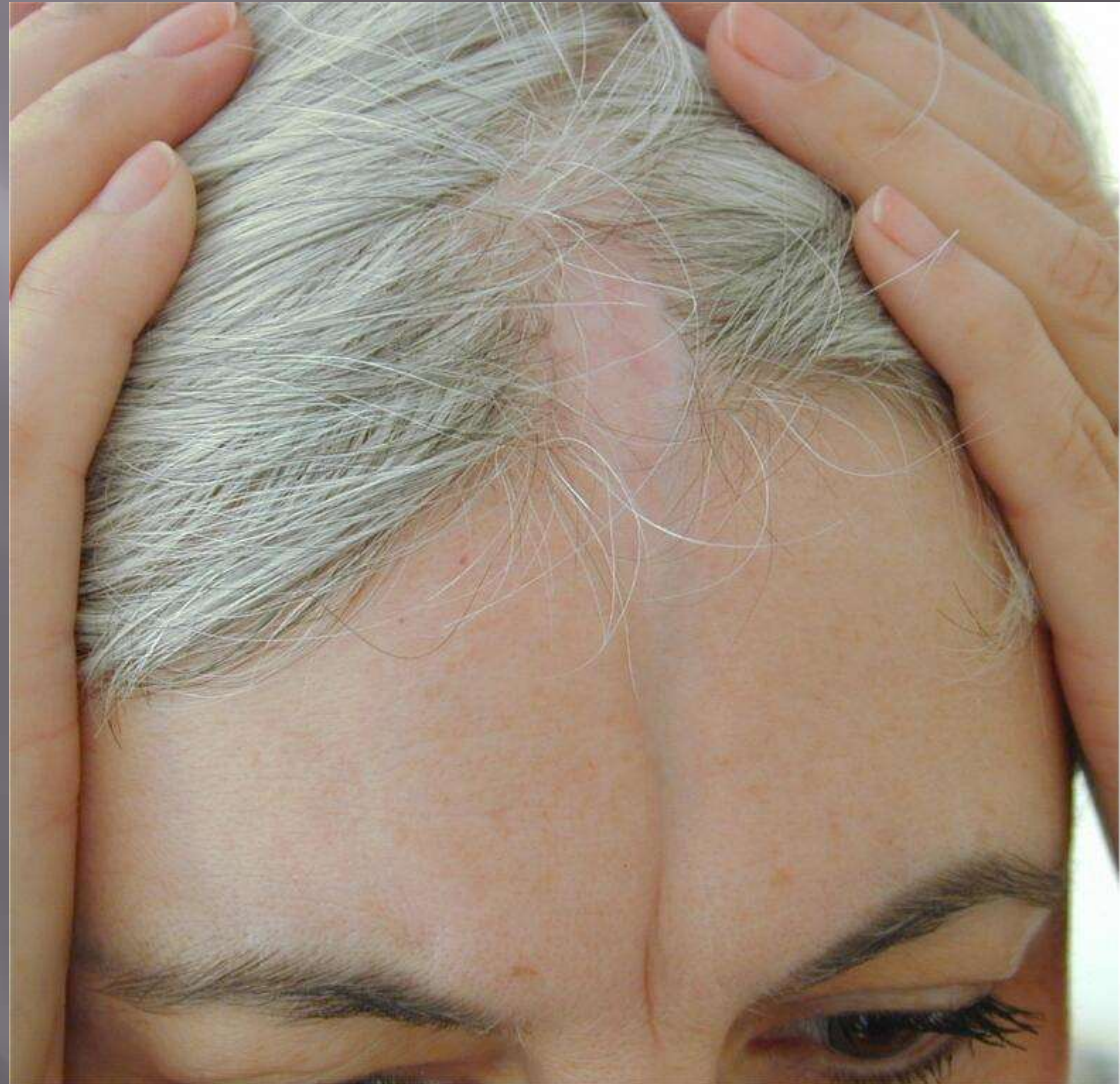

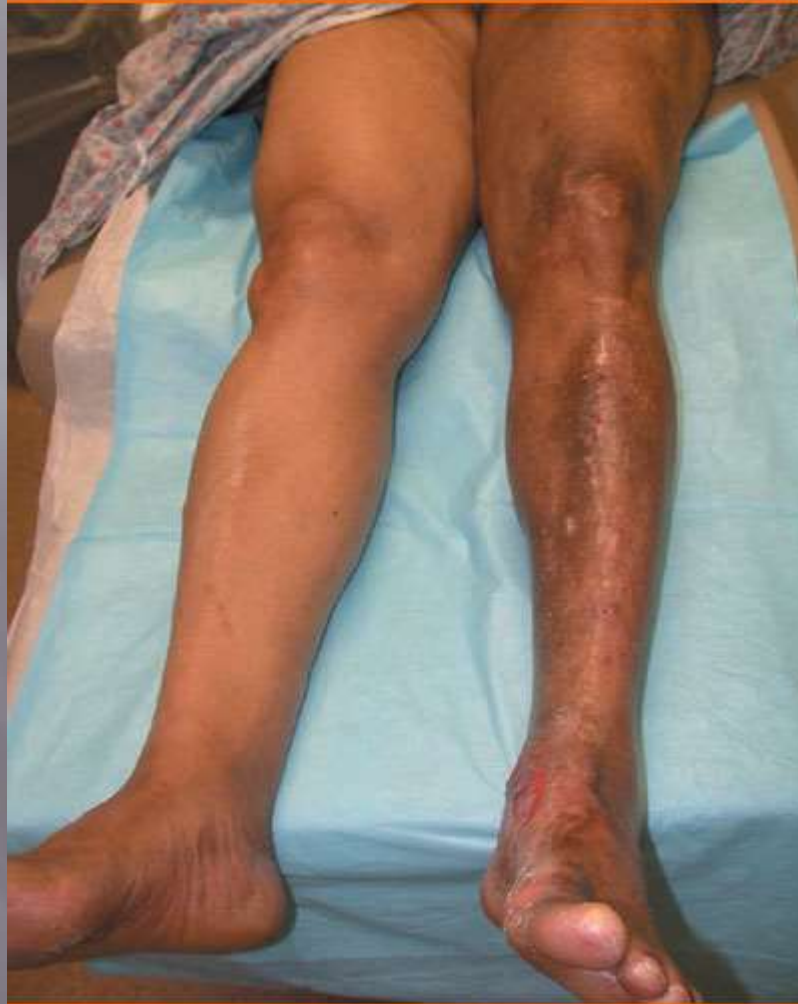

Source: Wounds © 2004 Health Management Publications, Inc.





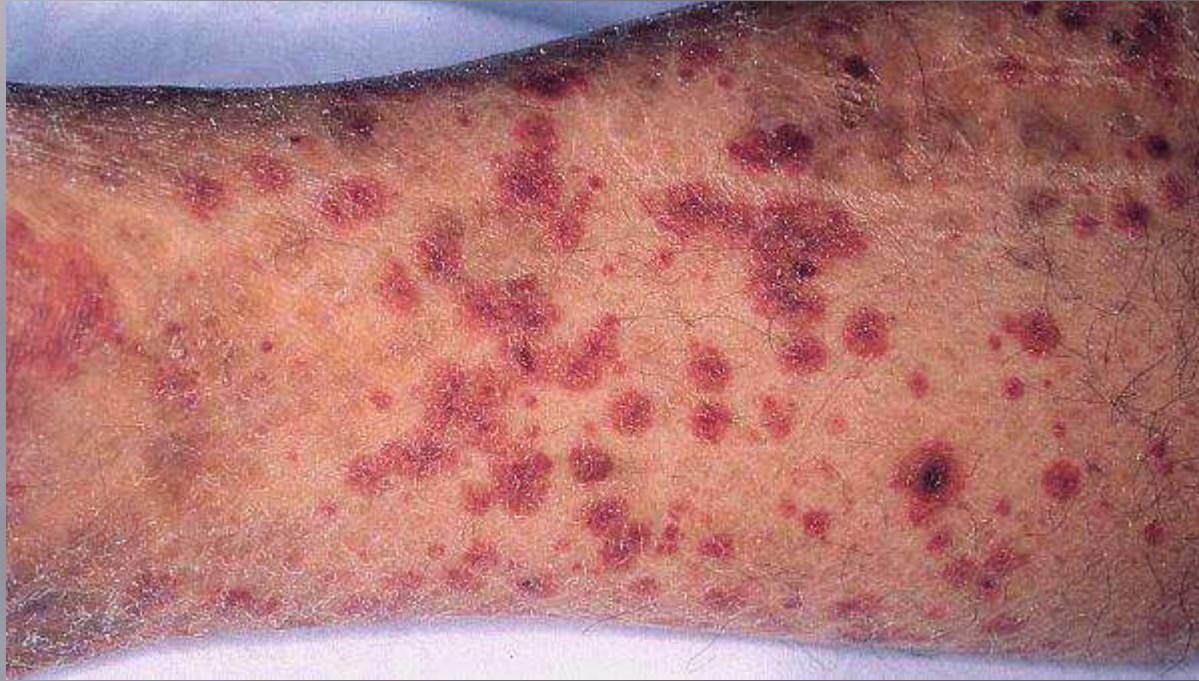

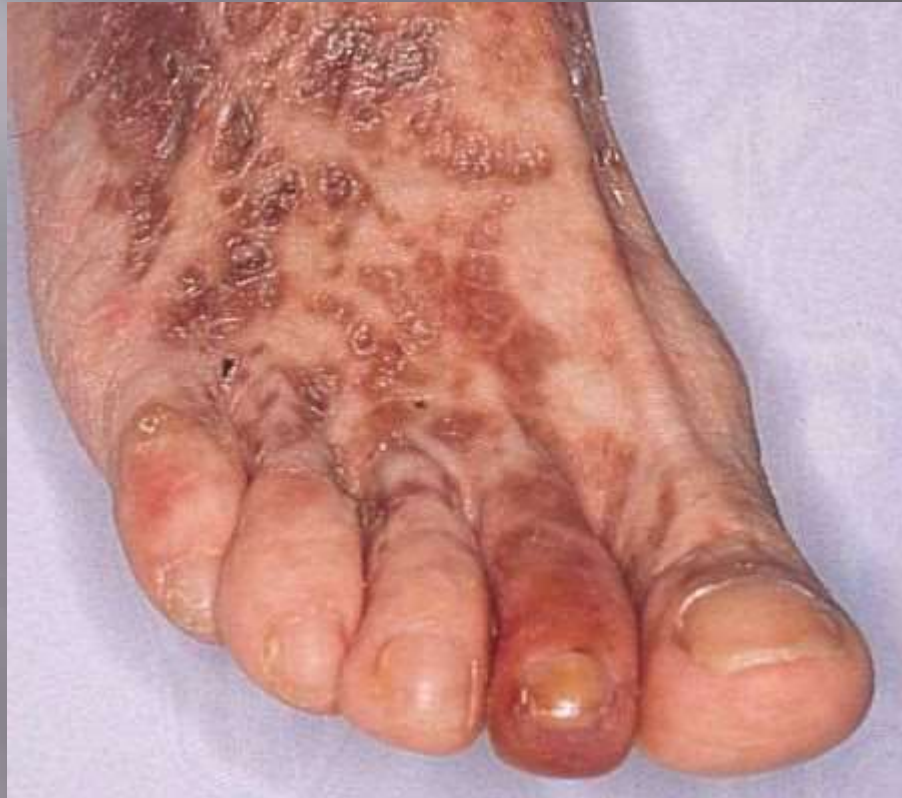

Small Vessel Vasculitis

Mixed cryoglobulinemia







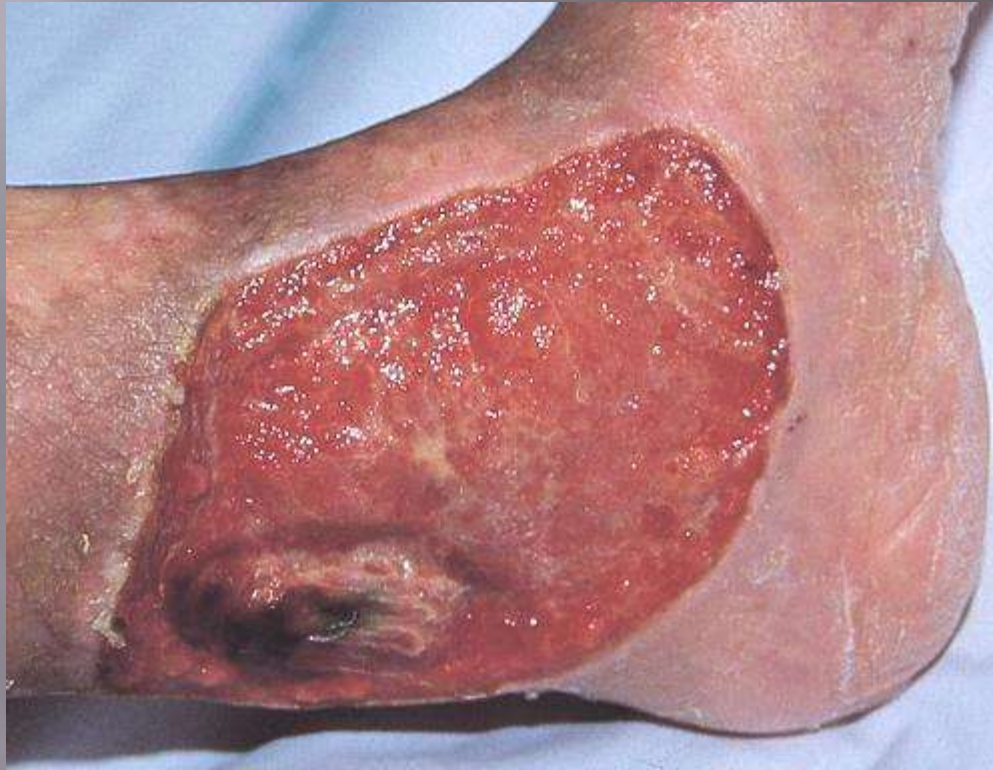

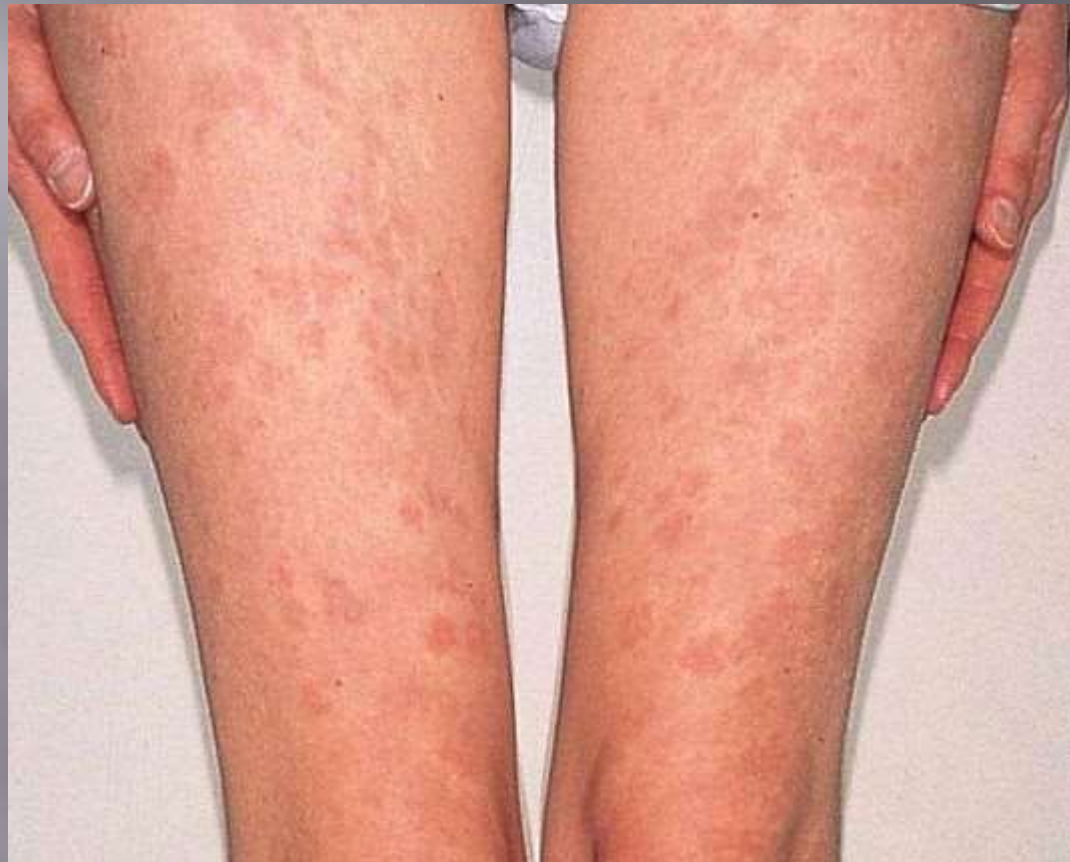

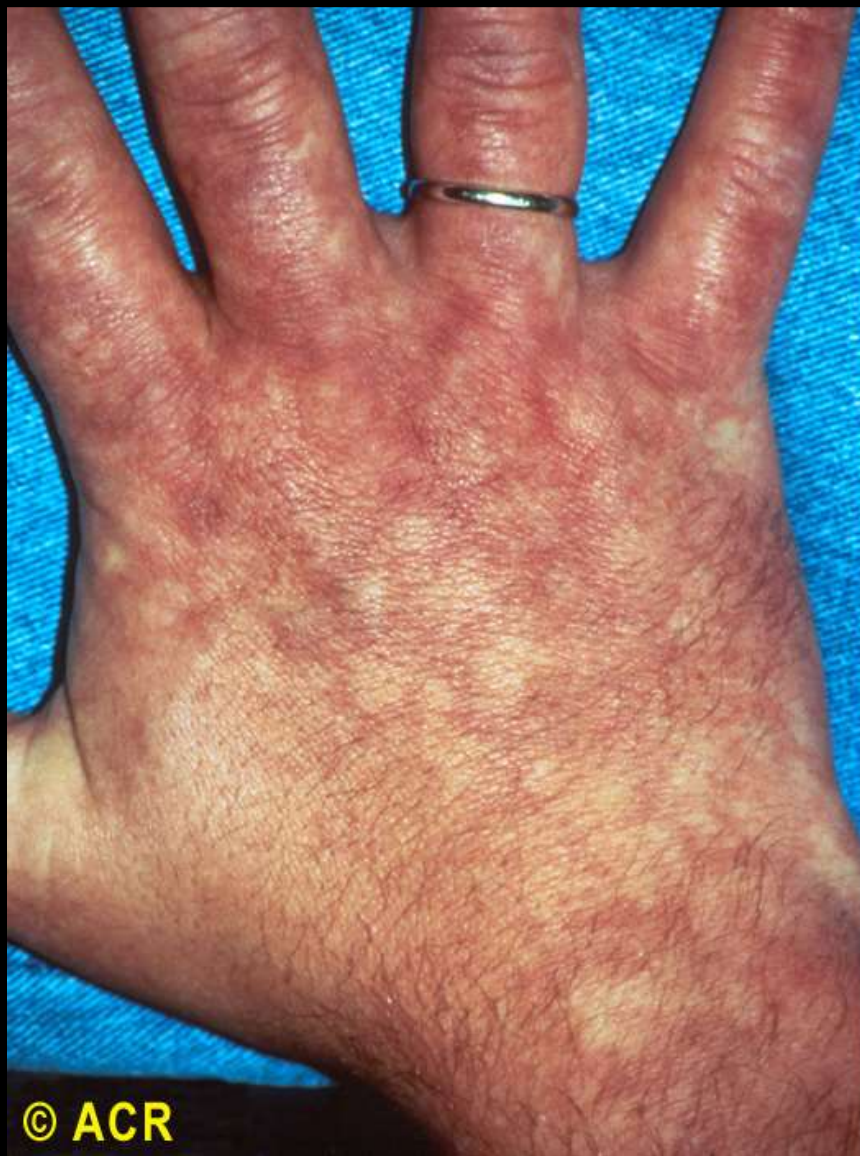

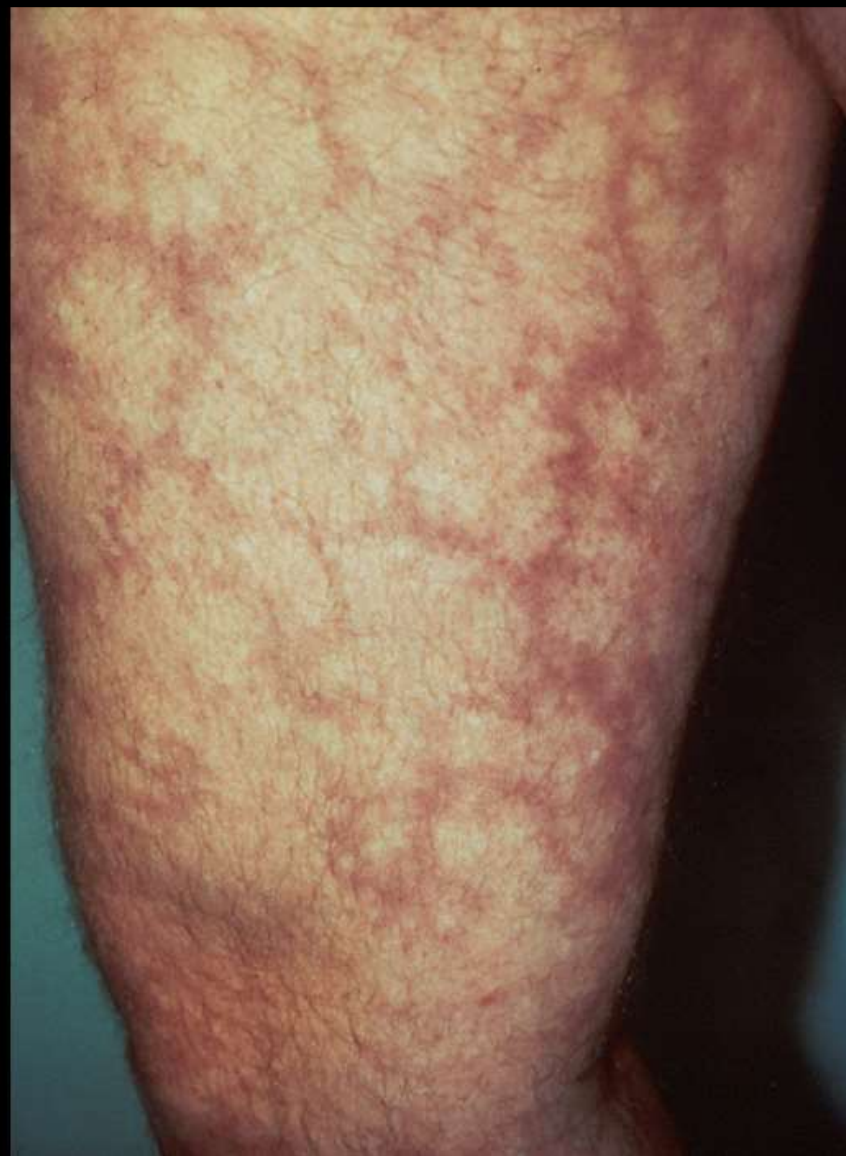

© ACR





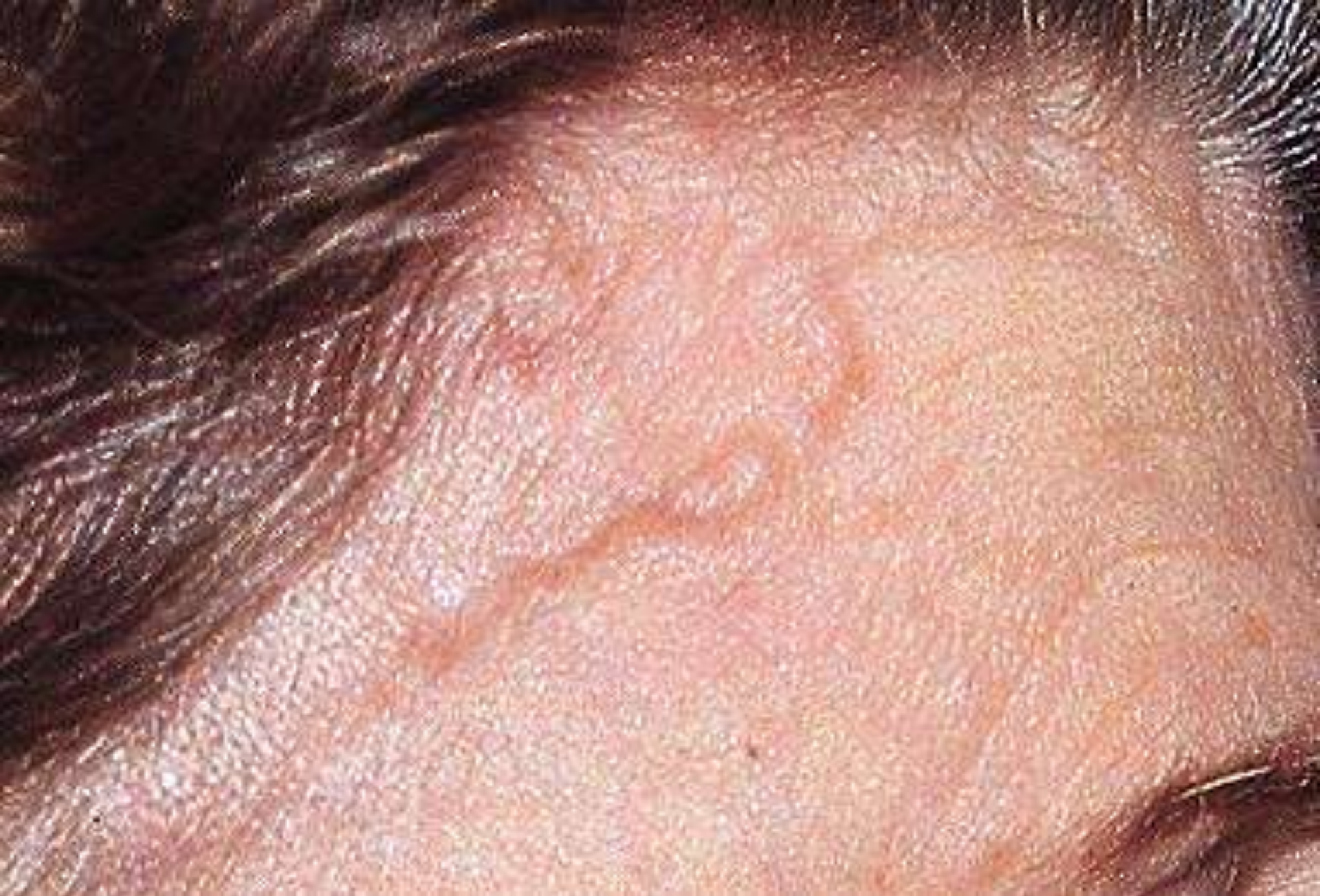

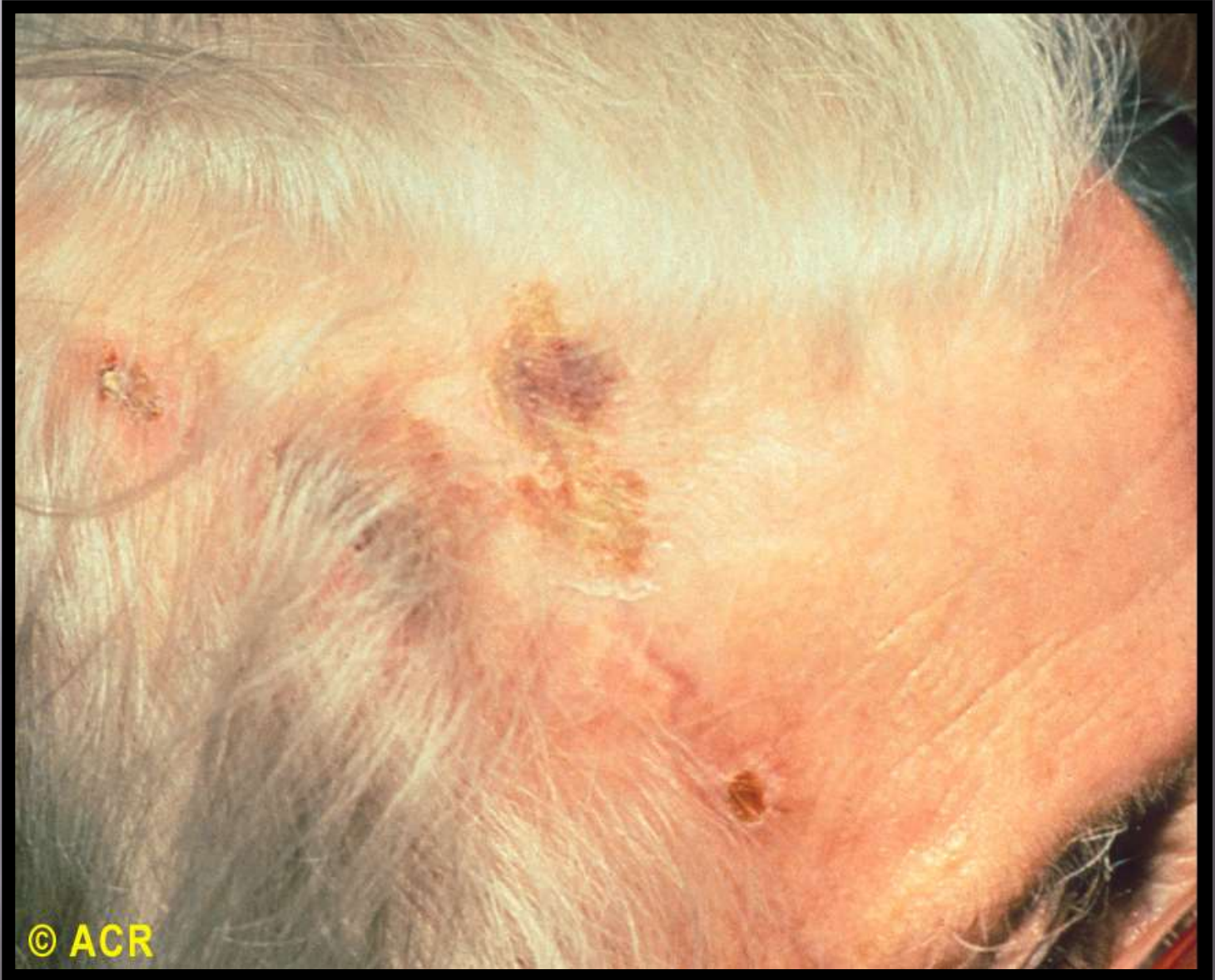

Splinter hemorrhage



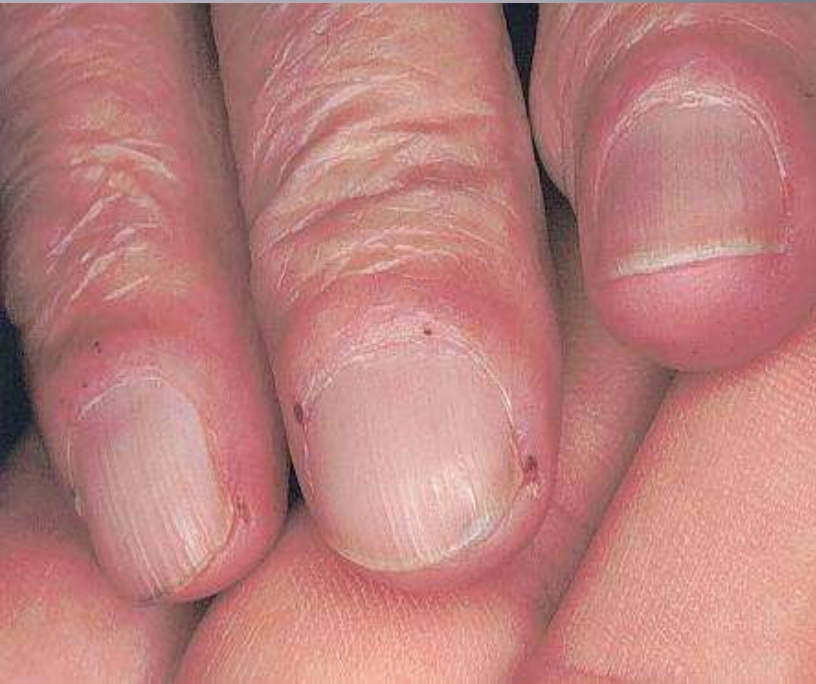

Copyright ForUsDocs.com